

Cite this article as: Evangelista A, Czerny M, Nienaber C, Schepens M, Rousseau H, Cao P *et al.* Interdisciplinary expert consensus on management of type B intramural haematoma and penetrating aortic ulcer. *Eur J Cardiothorac Surg* 2015;47:209–17.

Interdisciplinary expert consensus on management of type B intramural haematoma and penetrating aortic ulcer

Arturo Evangelista^{a,*}, Martin Czerny^{b,†}, Christoph Nienaber^c, Marc Schepens^d, Hervé Rousseau^e, Piergiorgio Cao^f, Sergio Moral^{a,†} and Rossella Fattori^g

^a Department of Cardiology, Hospital Universitario Vall d'Hebrón, Barcelona, Spain

^b Department of Cardiovascular Surgery, University Hospital Zurich, Zurich, Switzerland

^c Department of Cardiology, University of Rostock, Rostock, Germany

^d Department of Cardiovascular Surgery, AZ St Jan Hospital, Brugge, Belgium

^e Department of Radiology, Hôpital CHU Rangueil, Toulouse, France

^f Department of Vascular Surgery, Hospital San Camillo-Forlanini, Rome, Italy

^g Department of Interventional Cardiology, San Salvatore Hospital, Pesaro, Italy

* Corresponding author. Department of Cardiology, Hospital Universitario Vall d'Hebrón, Paseo Vall d'Hebron 119-129, 08035 Barcelona, Spain. Tel: +34-93-4893000; fax: +34-93-2746063; e-mail: aevangel@vhebron.net (A. Evangelista).

Received 17 July 2014; received in revised form 1 September 2014; accepted 4 September 2014

Summary

An expert panel on the treatment of type B intramural haematoma (IMH) and penetrating atherosclerotic ulcer (PAU) consisting of cardiologists, cardiothoracic surgeons, vascular surgeons and interventional radiologists reviewed the literature to develop treatment algorithms using a consensus method. Data from 46 studies considered relevant were retrieved for a total of 1386 patients consisting of 925 with IMH, and 461 with PAU. The weighted mean 30-day mortality from IMH was 3.9%, 3-year aortic event-related mortality with medical treatment 5.4%, open surgery 23.2% and endovascular therapy 7.1%. In patients with PAU early and 3-year aortic event-mortality rates with open surgery were 15.9 and 25.0%, respectively, and with TEVAR were 7.2 and 10.4%, respectively. According to panel consensus statements, haemodynamic instability, persistent pain, signs of impending rupture and progressive periaortic haemorrhage in two successive imaging studies require immediate surgical or endovascular treatment. In the absence of these complications, medical treatment is warranted, with imaging control at 7 days, 3 and 6 months and annually thereafter. In the chronic phase, aortic diameter >55 mm or a yearly increase ≥5 mm should be considered indications for open surgery or thoracic endovascular treatment, with the latter being preferred. In complicated type B aortic PAU and IMH, endovascular repair is the best treatment option in the presence of suitable anatomy.

Keywords: Intramural haematoma • Penetrating aortic ulcers • Thoracic endovascular therapy

INTRODUCTION

Aortic intramural haematoma (IMH) is an entity belonging to the spectrum of acute aortic syndrome (AAS) in which haemorrhage occurs in the media of the aortic wall in the absence of a demonstrable two-lumen flow and primary intimal tear [1]. IMH is diagnosed in the presence of circular or crescentic thickening >5 mm of the aortic wall in the absence of detectable blood flow in the vessel wall. The term penetrating aortic ulcer (PAU) describes the condition in which ulceration of an atherosclerotic lesion penetrates the internal elastic lamina into the media [1]. PAU is considered to be a disease of the intima (i.e. atherosclerosis), whereas aortic dissection and its variant (IMH) are fundamentally diseases of the media. Approximately 5–15% of AAS are diagnosed as IMH [2, 3] and 5% as PAU. Symptoms of these entities are similar to those of aortic dissection and may be indistinguishable, although patients are less likely to suffer from malperfusion syndrome. The main objective of

IMH and PAU treatment is to prevent aortic rupture or progression to classic dissection. As type A IMH and PAU have a high, early risk of complications and death with medical treatment alone, surgery is usually indicated [4]. A conservative approach to uncomplicated type B IMH such as antihypertensive treatment and watchful monitoring is currently preferred as it appears to be a safer strategy. However, in some cases, the disease may still progress despite optimal medical treatment. Notwithstanding some recommendations for endovascular repair of AAS [4–6], the indications in IMH and PAU remain controversial, and the general approach is to treat them like aortic dissection, even without scientific data. In the American Heart Association guidelines published in 2010, these entities were briefly discussed in the context of three overlapping aortic lesions: intimal defect without IMH, intimal defect with IMH and IMH without an intimal defect. The course, morbidity and mortality rates of each treatment remain unknown owing to the lack of published large series. Although recent studies reported the benefit of thoracic endovascular aortic repair (TEVAR) in the treatment of distal ascending aortic diseases [7], the present consensus will focus only on type B lesions.

[†]The first two authors equally contributed to this work.

[‡]Sergio Moral was not a member of the Expert Panel, but participated in the literature review, results analysis and editing.

This review of the literature was undertaken to identify current morbidity and mortality rates in the medical, surgical and endovascular treatment of IMH and PAU and, based on the results, develop treatment algorithms using a consensus method.

METHODS

Literature search

The review of the literature was planned in accordance with current guidelines for conducting comprehensive systematic reviews. The literature search was implemented to identify studies in peer-reviewed journals through a comprehensive search of computerized databases including PubMed and Ovid Medline. The search was inclusive up to February 2014 and limited to the past 20 years. Search strings included 'intramural hematoma and/or penetrating aortic ulcer' combined with the terms 'endovascular treatment', 'surgical treatment' and 'medical treatment'. The search was limited to articles on humans only with an abstract available in English. After relevant studies were identified, additional tangential searches were conducted using related article links within PubMed. The assessment of studies for inclusion and data extraction was conducted by one independent reviewer, and validated by the panelists during the first meeting. For clinical outcomes, definitions provided by authors of the studies were generally used. Only studies with specific analyses of type B involvement were included. Early mortality and morbidity rates were calculated perioperatively and 30 days postoperatively; late mortality and morbidity rates were calculated as death or events that occurred from Day 31 and beyond. Mortality related to aortic events during the first 3 years was specifically analysed to establish a similar follow-up period among treatment groups.

Expert panel

An expert panel of seven leaders in the treatment of type B IMH and PAU consisting of cardiologists, cardiothoracic surgeons, vascular surgeons and interventional radiologists was organized to participate in the consensus. All members represented the Western European geographical area and were from referral centres of aortic pathology. The members of the panel reviewed the available literature and provided a consensus for the treatment of these pathologies and tried to standardize definitions.

Consensus method

Current topics of debate in relation with the definition, predictive factors of complicated course and treatment of both entities were discussed from the results of published literature. Treatment algorithms were created when general agreement among members was reached. Focalized meetings were organized for the evaluation of the initial disagreement issues to achieve unanimous approval after a re-review of the medical literature.

Statistical analysis

Literature data were stratified by pathology and type of treatment (medical, TEVAR or open surgery). Number of cases, event rates

and weighted averages, obtained from the total of deaths with respect to the total number of cases, are specified in each table. Only comparisons of different treatment outcomes were combined when treatments were applied in similar populations (TEVAR vs open surgery).

SEARCH RESULTS

Aortic intramural haematoma

The literature search identified 157 potential publications. Of these, 30 were considered relevant for the purposes of this review. Several publications included clinical data on more than one treatment modality. The majority of the publications with clinical data were retrospective analyses. The 30 publications summarized included a total of over 900 patients who suffered from type B IMH; 731 patients underwent conservative medical management, 108 surgical treatment and 86 endovascular repair of the thoracic aorta (TEVAR) with different commercial and homemade stent grafts. Follow-up of patients was extensive and ranged up to 3 years.

Mortality in type B intramural haematoma. The weighted average 30-day mortality rate in patients with type B IMH was 3.9% and the overall late mortality rate in a mean follow-up of 36 months was 14.3% [8–26]. Predictors of mortality in the acute phase, i.e. persistent pain, haemodynamic instability, maximum aortic diameter (MAD) and periaortic haemorrhage were reported in only a few articles [18, 27]. Late mortality in type B IMH was due to aortic complications in at least 50% of cases; other causes were cancer, infections or other cardiovascular diseases [15, 17, 23].

Evolution of intramural haematoma. Sixteen of the selected publications contained data on IMH progression [10, 14–17, 19, 22, 23, 28–35]. Progression was defined as classical or localized dissection, impending rupture or aneurysm formation of the aorta. In general, IMH is more likely to stabilize or regress than to progress (58.5 vs 48.7%) at 1 year. The mean rate for progression to classic dissection was 5.3%, to localized dissection or ulcer-like projection (ULP) 25.3%, to rupture 3.9% and to aneurysm 26.6%. Mean rates for stabilization, regression and resolution were: 11.1, 32.1 and 59.9%, respectively. The morphological changes in IMH, particularly in the first 6 months, are very dynamic. Only nine studies distinguished between classic and localized dissection; this difference is significant since the latter causes most of the ULP images.

Predictors of complications. In the acute phase, persistent pain, haemodynamic instability, MAD, IMH wall thickness, presence of ULPs, pleural effusion or haemomediastinum and periaortic haemorrhage have been identified as predictors of complications (Table 1). Most of these predictors may be defined by imaging techniques:

- (i) MAD in the acute phase is one of the major predictors of progression in type B IMH [10, 27, 30, 36]. Patients with a MAD >45 mm have a higher risk of dissection, regardless of the location [17, 36].
- (ii) Wall thickness has been described as a predictor of progression [17, 29, 30, 33]; however, this issue is controversial [23]. Sueyoshi *et al.* [30] proposed a cut-off ≥ 10 mm, although this value varied considerably in the different series published from 10 to 15 mm.

Table 1: High-risk features of type B IMH based on the literature reviewed

High-risk feature	Cut-off or sign of complicated evolution
Age (years)	>70 [15, 36]
Initial aortic diameter (mm)	>45 [17, 36]
Mean aortic diameter growth rate (mm/year)	≥5 [4, 6]
Wall thickness of involved segment (mm)	≥10 [30]
Pleural effusion	Presence [27, 29]
Aortic ulcer	Presence [15, 26]
Ulcer-like projection	

IMH: intramural haematoma.

- (iii) The incidence of periaortic haemorrhage or pleural effusion is higher in IMH than in aortic dissection; in some studies, this incidence rate rose to 40% [23]. Some series-related pleural effusion led to unfavourable prognosis in IMH [27, 29, 33, 37]. However, there are at least two mechanisms to explain this finding, a leakage of blood from the aorta through microperforations, or a non-haemorrhagic exudate from aortic wall inflammatory reaction [38, 39] owing to the proximity of the IMH to the adventitia. The difference between the prognostic value of each type of pleural effusion may explain the discordance in the medical literature.
- (iv) ULP is a frequent finding in type B IMH, and its incidence rate ranges from 20–60% of cases [15, 26, 32, 33, 37, 40–42]. It is defined as a localized blood-filled pouch protruding into the haematoma of the aortic wall [32], with a wide communicating orifice of more than 3 mm [43]. In most cases, ULPs result from a localized dissection. The prognostic significance of ULP is unclear, and a discrepancy exists as to its real meaning in the context of type B IMH. This specific complication will be discussed in the treatment section.

Mortality and treatment strategies

Medical treatment. Mortality rates for patients with type B IMH who received medical treatment were identified in 18 publications [2, 9, 11–20, 22–26, 31]. Patients diagnosed with type B IMH were initially treated medically with beta blockers and other anti-hypertensive therapies. The mean mortality rate in the acute phase for these patients was 3.4% and within 3 years that related to aortic events was 5.4%.

Surgical treatment. Sixteen publications contained data regarding the mortality rates of surgical treatment in IMH [2, 9, 11–14, 16–20, 23–26, 31]. Patients with type B IMH were treated with open surgery when medical treatment failed and/or when the IMH progressed to dissection, aneurysm or rupture. The mortality rate in the acute phase was 16% and within 3 years that for surgical treatment in type B IMH was 23.2%.

Endovascular treatment. Data on endovascular treatment for IMH are scant. Mortality rates could be assessed from only nine articles [2, 17, 21–23, 31, 44–46]. The mean mortality rate in patients treated with TEVAR in the acute phase was 4.6% and within 3 years of follow-up was 7.1%. Indications for endovascular treatment are not well established; however, larger series

accepted invasive intervention in patients who showed signs of aortic rupture or aortic enlargement (MAD ≥55 mm or rapid enlargement of the affected aorta or ULP) during follow-up [15, 26]. In comparison with open surgery, fewer cases were treated in the acute phase (84.6%).

Complications in TEVAR

Complications in the use of TEVAR in IMH treatment were similar to those in other aortic diseases; however, endoleaks in the acute phase might be more frequent than in other TEVAR indications [47, 48]. Endoleaks and lesions of the intimal layer at the ends of the device frequently necessitated reintervention [21, 44, 49]. Some groups pointed out the presence of complications secondary to lesions caused in the intimal layer when the ends of the stent were placed in the aortic wall affected by the IMH [50]. Most of these cases initiated the formation of pseudoaneurysms, which required a new TEVAR [21, 50–53].

Penetrating aortic ulcer

Penetrating aortic ulcer is an entity defined as a focal lesion that ulcerates the intima and disrupts the internal elastic lamina of the aortic wall [1]. There are two main aetiologies: PAUs and ULPs secondary to intimal rupture during IMH evolution. Clinical overlap between PAU and ULP in past decades has provoked confusion regarding frequency, prognosis and management of these entities. PAU refers to an ulcerating atherosclerotic lesion that penetrates the elastic lamina and may be surrounded by a localized haematoma (Fig. 1). In this literature review of PAU, articles are included considering each author's definition except when they use this term in the context of a ULP secondary to an IMH complication. Although the true prevalence of PAU is not fully known owing to the clinical overlapping with ULP, previous studies suggested an incidence rate of PAU in AAS ranging 2–11% [54, 55], and autopsy series found nearly 5% of dissections originating from a PAU [56].

Mortality in penetrating atherosclerotic ulcer. Little is known of the mortality risk of PAU. Some authors considered it to pose a higher risk than classic aortic dissection. However, others reported that disease progression is slow, with a low prevalence of acute rupture. These discrepancies can be explained by differences in patient selection, particularly when cases have an incidental diagnosis or are secondary to AAS.

Predictors of complications. Spontaneous rupture of the aorta in PAU is a rare condition in the absence of AAS or severe progressive dilatation. However, in symptomatic patients, the risk of complications may be high. Significant predictors of aortic rupture have been considered to be recurrent or refractory pain despite medical treatment [31, 57–59], haemodynamic instability, periaortic bleeding or significant/progressive pleural effusion [31, 47], association with IMH [31, 60] and large ulcer size. In some cases, PAUs evolve with surrounding IMHs and in others with saccular aneurysm formation [17, 61]. There is no consensus on ulcer size cut-off values; however, growth rate and MAD at the site of the lesion have been considered, as in other aortic entities [4, 47].

Treatment of PAU. Considerable controversy exists regarding the natural history of penetrating ulcers and, accordingly, the indications for open surgical or endovascular treatment. A number of authors reported satisfactory results with a conservative

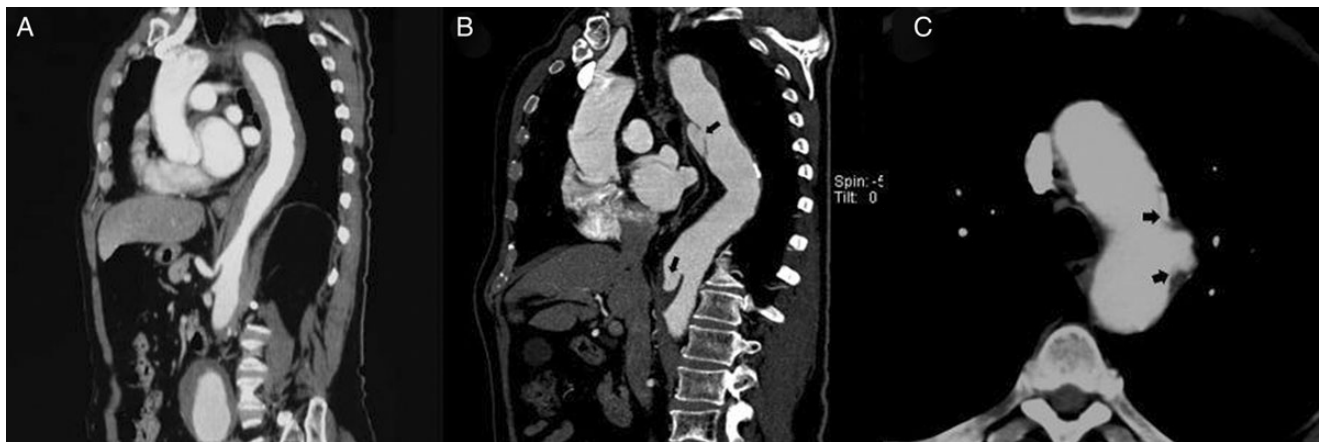

Figure 1: (A) CT image of an intramural haematoma in the descending thoracic aorta at the diagnosis of the acute aortic syndrome. (B) Development of two ulcer-like projections in the same patient at sixth months CT control (black arrows). (C) Penetrating atherosclerotic ulcer in the aortic arch. Significant atherosclerosis and calcification of the borders of the lesion (black arrows) with deformation of the external morphology of the vessel.

approach to PAU [11, 62]. However, in most of those reports, PAU were ULP in the context of IMH [48, 60]. Nevertheless, most authors suggested that surgical intervention with grafting of the affected area was the treatment of choice owing to a possible malignant course [31]. Most patients presenting PAU may not be candidates for conventional surgery owing to their general status or significant comorbidities [52]. Conventional surgery for PAU was associated with a mortality rate of 15.9% [31, 55, 60–65]. It is obvious that patients undergoing surgery for PAU are the ones with a negative selection bias as the natural course of their disease warrants treatment but endovascular therapy is not feasible. As patients develop a PAU as a result of a severe systemic obliterative process, they are usually affected by any of several kinds of symptomatic obliterative arteriopathy limiting the success of surgical therapy. It remains to the individual clinical situation as well as to the estimation of the treating physician to determine a conservative option if the operative risk is deemed unacceptably high.

As PAU is commonly observed as a segmental localized wall lesion, it is an ideal target for endovascular stent grafting. Early mortality in TEVAR is estimated to be 7.2% [48, 66–74]. The presence of associated IMH may increase the risk of treatment failure, aortic rupture or aorta-related death [75], thereby highlighting the need for careful planning, prudent balancing of the benefits of a possible delayed treatment to avoid fragility of the affected aortic wall and other complications such as leaks, strokes etc. Moreover, in one of the larger series published, Geisbüsch *et al.* [48] reported a total of nine primary (19%: 4% of type I endoleak, 13% of type II endoleak and 2% of type IV endoleak) and two secondary (4%: 2% of type I endoleak and 2% of type IV endoleak) endoleaks among 48 patients. Reintervention was necessary in 4 of these 11 endoleaks (36%). Owing to the occurrence of secondary endoleaks, close life-long follow-up was recommended in these patients [47]. In Table 2, the suggested indications for stent-graft repair are defined, based on the medical literature reviewed.

DISCUSSION AND PANEL CONSENSUS

Considerable controversy exists regarding the natural history of these diseases and, consequently, the indication for open surgery or TEVAR. Recent published guidelines [4] and a task force [6] discussed the three overlapping aortic lesions: intimal defect without

Table 2: High-risk features of type B PAU based on the medical literature reviewed and recommendations for invasive treatment

High-risk feature	Indication
Symptomatic patient	Symptoms despite medical treatment [31, 57–59]
Asymptomatic patient	
Pleural effusion	Increase in pleural effusion [31, 47]
IMH-associated	Presence of IMH [31, 47]
Initial PAU depth and diameter ^a	Large initial PAU depth (>10 mm) and diameter (>20 mm) or high growth rate size [31]

^aControversial: not fully accepted, and cut-off value unclear. IMH: intramural haematoma; PAU: penetrating atherosclerotic ulcer.

IMH, intimal defect with IMH and IMH without an intimal defect. Thus, no specific recommendations were provided for the management in acute, subacute or chronic phases of these different entities or, more specifically, IMH complicated by ULP versus PAU surrounded by IMH.

Medical treatment was indicated in patients with an uncomplicated course, whereas endovascular or surgical therapy was generally considered in complicated cases. This issue is particularly important for understanding the obtained results and the subsequent recommendations of the expert panel. The strength of proposals provided by this document is limited because of the large heterogeneity among studies and the absence of randomized trials comparing TEVAR, with open surgery and medical therapy.

Aortic intramural haematoma

Results of the literature review showed that type B IMH presented a low mortality rate in the acute phase. However, persistent pain despite medical treatment, haemodynamic instability, MAD >55 mm and significant periaortic haemorrhage are predictors of acute-phase mortality. In these cases, invasive treatment is indicated. The mortality rate in acute phase in complicated cases treated with open surgery was 16% and with TEVAR 4.6%.

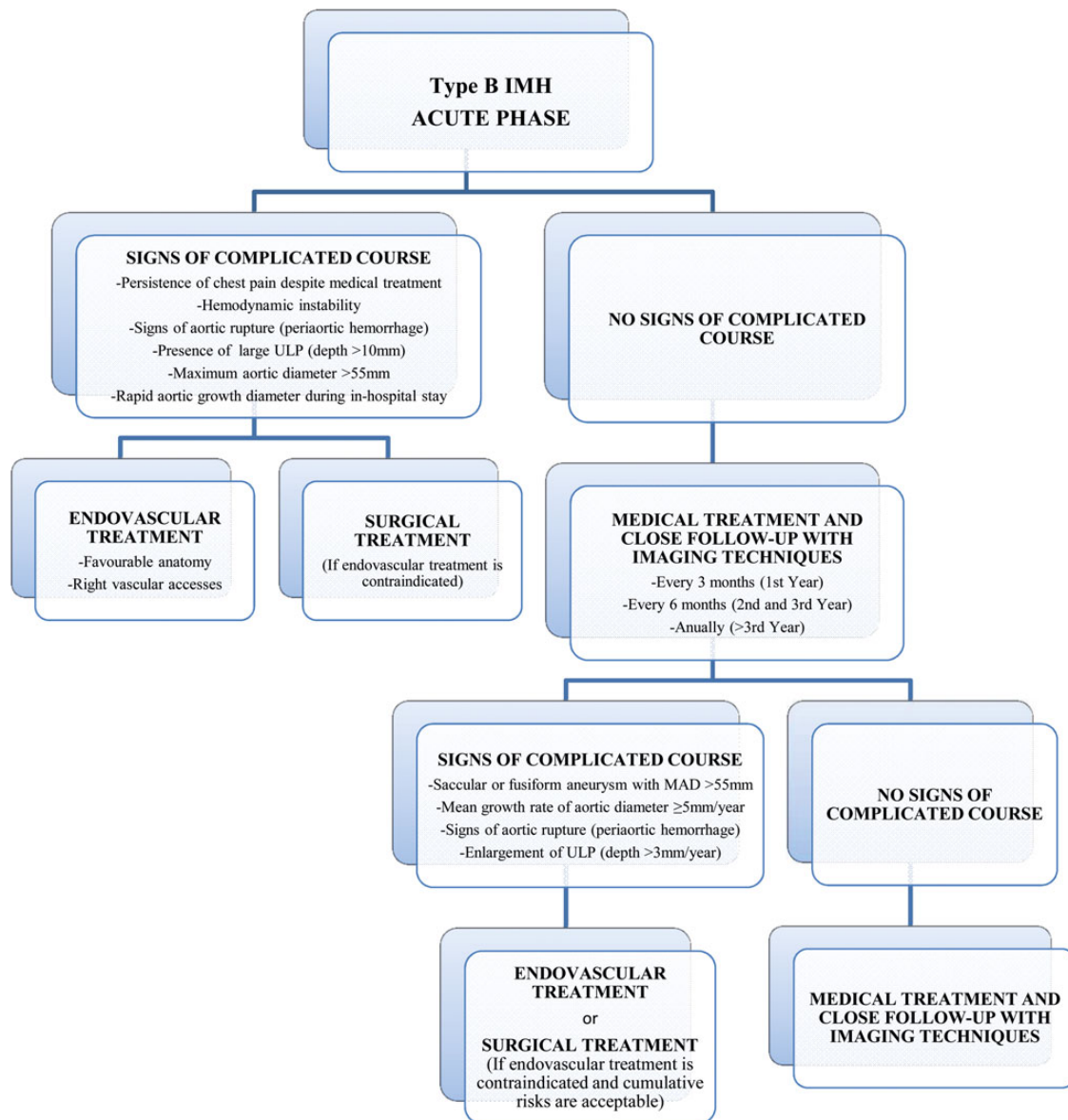

Figure 2: Acute and chronic management pathway for type B IMH. ULP: ulcer-like projection; MAD: maximum aortic diameter; IMH: intramural haematoma.

However, these results may be biased owing to a tendency to report positive results of a novel technique. The main limitation of TEVAR in the acute phase is the high risk of secondary endoleaks and intimal ruptures or pseudoaneurysm formation, when the ends of the device are placed in the aortic wall affected by the IMH [21, 44, 49], secondary to mechanical stress and the pulsatile force acting on the stent ends [21, 50]. Sufficient landing zones, a minimum of 15 mm from the affected zone [60], are necessary and, in some cases, a considerable portion of the proximal and distal aorta needs to be covered [76]. Nevertheless, as aortic coverage length represents an independent predictor for spinal cord ischaemia, the risk of occlusion of segmental arteries is increased and should be prevented whenever possible. Usually, 10–20% oversizing with respect to the aortic diameter is recommended in order to promote aneurysm sac exclusion and avoid stent-graft migration. However, in a fragile aortic wall, such as in an IMH, a compromise between stent-graft fixation and the risk of iatrogenic dissection may indicate the use of inferior oversizing (not more than 10%) and the choice of the most flexible device.

This concept is crucial when the haemorrhage is extended to the proximal aortic neck. Furthermore, caution has been advised against aggressive attempts to balloon-dilate landing zones to avoid stent-graft erosion into the aortic wall. When treatment of IMH in an acute stage is clinically necessary, e.g. when there is persistent pain with medical management, severe expansion >5 mm or signs of impending rupture, anchorage of the endograft in the noninvolved aortic wall is required. Thus, in these cases, open surgery performed by expert groups may remain preferable.

From the acute phase, the intramural haemorrhage evolves with fibrotic changes and the aortic wall becomes more stable after 2 months. Over 40% of cases can show complete regression in the first 6 months; however, a high percentage of the remainder could evolve to classic or localized dissection and aortic aneurysm. Although recommendations for surgical treatment or TEVAR are well established and similar for cases of classic dissection or aneurysm, many controversial points exist in the treatment of localized dissection and ULP. While some series reported a high risk of complications in cases of IMH with ULP, others

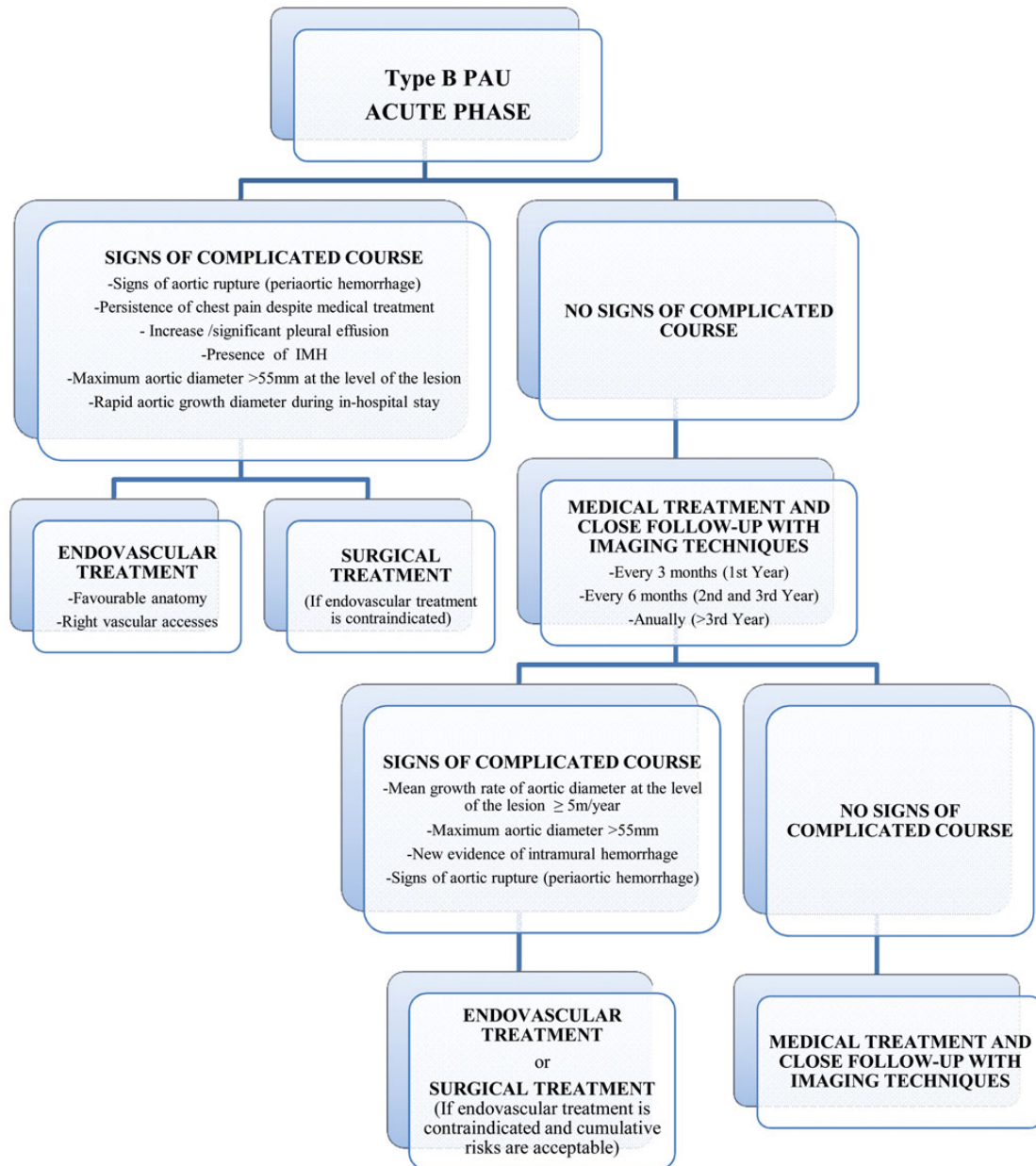

Figure 3: Acute and chronic management pathway for type B PAU. IMH: intramural haematoma; PAU: penetrating atherosclerotic ulcer.

demonstrated a more benign course. Although invasive treatment was indicated due to the diagnosis of a new ULP in the majority of cases described in the literature [31], only a few series reported sudden death or aortic rupture related to this complication [26]. Initial depth of ULP seems to be a prognostic factor in these cases [31, 40]. Nevertheless, the cut-off value to indicate invasive treatment remains unclear. Medical treatment and close follow-up with imaging techniques every 3 months is the recommended management in patients with IMH and ULP without persistent pain or signs of aortic rupture in the first year. Thus, when ULP size remains stable, follow-up can be made every 6 months and annually beyond the third year. During follow-up, a ULP may remain stable, show regression or increase in size. Invasive treatment of IMH is indicated if MAD >55 mm or mean growth rate is ≥ 5 mm/year. Initial depth of ULP >10 mm requires a close follow-up, and in spite of the lack of published series, values >15 mm

could be an indication of endovascular treatment. This latter indication necessitates the measurements being repeated using the same imaging technique, at the same aortic level, with side-by-side comparison. Treatment by TEVAR or open surgery should be based on the anatomical features of the lesion, patient comorbidities, anatomical constraints related to endograft technology and experience and results of the centre in both therapeutic strategies. In any event, closer follow-up with imaging techniques is necessary after TEVAR in these patients (Fig. 2).

Penetrating aortic ulcer

The first step in choosing the correct management of an aortic ulcer is to distinguish PAU from ULP. Usually, in the context of an AAS, ULP is not detected in the first imaging study, since this

lesion appears some days or weeks after of acute IMH. In contrast, when a PAU is the cause of AAS, it must be diagnosed in the first study. Some imaging findings could aid the differential diagnosis, e.g. the presence of atherosclerotic plaque and some morphological characteristics defined by multidetector CT or transoesophageal echocardiography (TEE).

Generally, a PAU presents many irregularities in the intimal layer, with calcification of the ulcer edges, typical of atherosclerotic plaques, and could be accompanied by a haematoma localized around the lesion. On the other hand, a ULP is detected during the course of an IMH, and frequently appears as an image of intimal rupture with a small intimal flap. Unfortunately, differentiation of the two entities is not always possible owing to the rapid tempo of morphological evolution. Thus, depending on exactly when an imaging 'snapshot' is taken after the onset of symptoms, a ULP may be erroneously interpreted as a PAU.

Differentiation of both entities is crucial since a PAU surrounded by an IMH has a higher risk of aortic rupture than an IMH complicated with a ULP or localized dissection. A PAU with persistent pain, with an IMH or periaortic haemorrhage must be treated surgically or with TEVAR. In these cases, the lesion is frequently localized and permits endovascular treatment without the risk of intimal ruptures at the ends of the device. The mortality rate in the acute phase of open surgical treatment was 15.9 vs 7.2% of TEVAR. Considering that many patients are inoperable or run a prohibitively high open surgery risk, TEVAR may be an excellent therapeutic option.

In asymptomatic patients with a non-complicated PAU, general treatment recommendations have yet to be defined owing to the lack of reliable data concerning the natural course of the disease. Patients with PAU often have extensive arteriosclerotic disease, possibly including peripheral occlusive disease, which renders a suitable TEVAR access challenging. Therefore, meticulous examination of the access vessels is mandatory to achieve safe access. Although TEVAR has yielded favourable perioperative results, the available mid-term outcomes underline the significance of comorbidities: the 5-year survival rate is around 65% [48, 72]. Coronary artery disease, neurological complications and the risk of endoleak should be considered. Severe coronary disease is a common finding in patients with PAU, and cardiac complications are frequently observed after TEVAR. Thus, meticulous preoperative cardiologic evaluation is warranted. Patients with thoracic aortic disease who undergo surgical or endovascular intervention and present symptoms or findings of myocardial ischaemia should be studied to determine whether significant coronary artery disease is present. Multidetector computed tomography coronary angiography or cardiac catheterization is advisable in preoperative evaluation of these patients. In cases of unstable coronary syndromes, revascularization prior to or at the time of surgical or endovascular aortic treatment is recommended [4]. The reported risk of stroke is similar for TEVAR and open surgery in the reviewed literature (4 vs 7%, respectively) [47, 60]. The use of TEE for monitoring the procedure may minimize the risk of embolic stroke caused by guide-wire manipulation in the presence of high-grade atheroma of the aortic arch and prevent secondary endoleaks due to laminated thrombi in stent-graft landing zones.

In asymptomatic patients, without signs of aortic rupture, aortic ulcer size and MAD must be evaluated. When an aortic ulcer shows a mean growth rate ≥ 5 mm/year or MAD > 55 mm, TEVAR should be considered; however, it is imperative to assess the risk/benefits of TEVAR in relation to age and possible comorbidities. In cases without surgical treatment criteria, follow-up every 6

months with imaging techniques for the first 3 years and every year thereafter is recommended (Fig. 3).

CONCLUSIONS

Endovascular repair has become the first option in the treatment of complicated type B aortic PAU and IMH, mainly when lesions are localized and there are no constraints for endograft technology. The low mortality rate in published series and the high percentage of good results of stent-graft repair have been the keystones of this success. In comparison with open surgery results at centres of excellence, TEVAR seems to be a more accessible and less demanding treatment at centres where this technique is usually carried out. However, owing to the lack of randomized, controlled trials, some doubts remain, which may be resolved with the increasing use of these techniques in coming years.

Funding

The literature search was partially sponsored by an educational grant provided by Medtronic, Inc.

Conflict of interest: none declared.

REFERENCES

- [1] Vilacosta I, Aragoncillo P, Cañadas V, San Román JA, Ferreirós J, Rodríguez E. Acute aortic syndrome: a new look at an old conundrum. *Heart* 2009; 95:1130–9.
- [2] Evangelista A, Mukherjee D, Mehta RH, O'Gara PT, Fattori R, Cooper JV *et al.* Acute intramural hematoma of the aorta: a mystery in evolution. *Circulation* 2005;111:1063–70.
- [3] Maraj R, Rerkpattanapipat P, Jacobs LE, Makornwattana P, Kotler MN. Meta-analysis of 143 reported cases of aortic intramural hematoma. *Am J Cardiol* 2000;86:664–8.
- [4] Hiratzka LF, Bakris GL, Beckman JA, Bersin RM, Carr VF, Casey DE Jr *et al.* 2010 ACCF/AHA/AATS/ACR/ASA/SCA/SCAI/SIR/STS/SVM guidelines for the diagnosis and management of patients with Thoracic Aortic Disease: a report of the American College of Cardiology Foundation/American Heart Association Task Force on Practice Guidelines, American Association for Thoracic Surgery, American College of Radiology, American Stroke Association, Society of Cardiovascular Anesthesiologists, Society for Cardiovascular Angiography and Interventions, Society of Interventional Radiology, Society of Thoracic Surgeons, and Society for Vascular Medicine. *Circulation* 2010;121:e266–369.
- [5] Baikoussis NG, Apostolakis EE, Siminelakis SN, Papadopoulos GS, Goudevenos J. Intramural haematoma of the thoracic aorta: who's to be alerted the cardiologist or the cardiac surgeon? *J Cardiothorac Surg* 2009; 4:54.
- [6] Svensson LG, Kouchoukos NT, Miller DC, Bavaria JE, Coselli JS, Curi MA *et al.* Society of Thoracic Surgeons Endovascular Surgery Task Force. Expert consensus document on the treatment of descending thoracic aortic disease using endovascular stent-grafts. *Ann Thorac Surg* 2008; 85(1 Suppl):S1–41.
- [7] Metcalfe MJ, Karthikesalingam A, Black SA, Loftus IM, Morgan R, Thompson MM. The first endovascular repair of an acute type A dissection using an endograft designed for the ascending aorta. *J Vasc Surg* 2012;55: 220–2.
- [8] Robbins RC, McManus RP, Mitchell RS, Latter DR, Moon MR, Olinger GN *et al.* Management of patients with intramural hematoma of the thoracic aorta. *Circulation* 1993;88(5 Pt 2):111–10.
- [9] Nienaber CA, Richartz BM, Rehders T, Ince H, Petzsch M. Aortic intramural haematoma: natural history and predictive factors for complications. *Heart* 2004;90:372–4.

- [10] Sueyoshi E, Matsuoka Y, Sakamoto I, Uetani M, Hayashi K, Narimatsu M. Fate of intramural hematoma of the aorta: CT evaluation. *J Comput Assist Tomogr* 1997;21:931-8.
- [11] Harris KM, Braverman AC, Gutierrez FR, Barzilai B, Dávila-Román VG. Transesophageal echocardiographic and clinical features of aortic intramural hematoma. *J Thorac Cardiovasc Surg* 1997;114:619-26.
- [12] Moriyama Y, Yotsumoto G, Kuriwaki K, Watanabe S, Hisatomi K, Shimokawa S *et al.* Intramural hematoma of the thoracic aorta. *Eur J Cardiothorac Surg* 1998;13:230-9.
- [13] Midiri M, Strada A, Stabile Ianora AA, Scialpi M, D'Agostino D, De Luca Tupputi Schinosa L *et al.* Aortic intramural hematoma: aspects with spiral computerized tomography. *Radiol Med* 2000;100:133-8.
- [14] Song JK, Kim HS, Song JM, Kang DH, Ha JW, Rim SJ *et al.* Outcomes of medically treated patients with aortic intramural hematoma. *Am J Med* 2002;113:181-7.
- [15] Kaji S, Akasaka T, Katayama M, Yamamoto A, Yamabe K, Tamita K *et al.* Long-term prognosis of patients with type B aortic intramural hematoma. *Circulation* 2003;108(Suppl 1):I1307-11.
- [16] Timperley J, Ferguson JD, Niccoli G, Prothero AD, Banning AP. Natural history of intramural hematoma of the descending thoracic aorta. *Am J Cardiol* 2003;91:777-80.
- [17] Evangelista A, Dominguez R, Sebastia C, Salas A, Permanyer-Miralda G, Avegliano G *et al.* Long-term follow-up of aortic intramural hematoma: predictors of outcome. *Circulation* 2003;108:583-9.
- [18] von Kodolitsch Y, Csösz SK, Koschky DH, Schalwat I, Loose R, Karck M *et al.* Intramural hematoma of the aorta: predictors of progression to dissection and rupture. *Circulation* 2003;107:1158-63.
- [19] Sueyoshi E, Sakamoto I, Fukuda M, Hayashi K, Imada T. Long-term outcome of type B aortic intramural hematoma: comparison with classic aortic dissection treated by the same therapeutic strategy. *Ann Thorac Surg* 2004;78:2112-7.
- [20] Moizumi Y, Komatsu T, Motoyoshi N, Tabayashi K. Clinical features and long-term outcome of type A and type B intramural hematoma of the aorta. *J Thorac Cardiovasc Surg* 2004;127:421-7.
- [21] Monnin-Bares V, Thony F, Rodiere M, Bach V, Hacini R, Blin D *et al.* Endovascular stent-graft management of aortic intramural hematomas. *J Vasc Interv Radiol* 2009;20:713-21.
- [22] Li DL, Zhang HK, Cai YY, Jin W, Chen XD, Tian L *et al.* Acute type B aortic intramural hematoma: treatment strategy and the role of endovascular repair. *J Endovasc Ther* 2010;17:617-21.
- [23] Park GM, Ahn JM, Kim DH, Kang JW, Song JM, Kang DH *et al.* Distal aortic intramural hematoma: clinical importance of focal contrast enhancement on CT images. *Radiology* 2011;259:100-8.
- [24] Shimizu H, Yoshino H, Udagawa H, Watanuki A, Yano K, Ide H *et al.* Prognosis of aortic intramural hemorrhage compared with classic aortic dissection. *Am J Cardiol* 2000;85:792-5.
- [25] Srichai MB, Lieber ML, Lytle BW, Kasper JM, White RD. Acute dissection of the descending aorta: noncommunicating versus communicating forms. *Ann Thorac Surg* 2004;77:2012-20.
- [26] Kitai T, Kaji S, Yamamoto A, Tani T, Kinoshita M, Ehara N *et al.* Impact of new development of ulcer-like projection on clinical outcomes in patients with type B aortic dissection with closed and thrombosed false lumen. *Circulation* 2010;122(11 Suppl):S74-80.
- [27] Evangelista A, Dominguez R, Sebastia C, Salas A, Permanyer-Miralda G, Avegliano G *et al.* Prognostic value of clinical and morphologic findings in short-term evolution of aortic intramural haematoma. Therapeutic implications. *Eur Heart J* 2004;25:81-7.
- [28] Murray JG, Manisali M, Flamm SD, VanDyke CW, Lieber ML, Lytle BW *et al.* Intramural hematoma of the thoracic aorta: MR image findings and their prognostic implications. *Radiology* 1997;204:349-55.
- [29] Choi SH, Choi SJ, Kim JH, Bae SJ, Lee JS, Song KS *et al.* Useful CT findings for predicting the progression of aortic intramural hematoma to overt aortic dissection. *J Comput Assist Tomogr* 2001;25:295-9.
- [30] Sueyoshi E, Imada T, Sakamoto I, Matsuoka Y, Hayashi K. Analysis of predictive factors for progression of type B aortic intramural hematoma with computed tomography. *J Vasc Surg* 2002;35:1179-83.
- [31] Ganaha F, Miller DC, Sugimoto K, Do YS, Minamiguchi H, Saito H *et al.* Prognosis of aortic intramural hematoma with and without penetrating atherosclerotic ulcer: a clinical and radiological analysis. *Circulation* 2002;106:342-8.
- [32] Sueyoshi E, Matsuoka Y, Imada T, Okimoto T, Sakamoto I, Hayashi K. New development of an ulcerlike projection in aortic intramural hematoma: CT evaluation. *Radiology* 2002;224:536-41.
- [33] Lee YK, Seo JB, Jang YM, Do KH, Kim SS, Lee JS *et al.* Acute and chronic complications of aortic intramural hematoma on follow-up computed tomography: incidence and predictor analysis. *J Comput Assist Tomogr* 2007;31:435-40.
- [34] Lee C, Kang J, Lee HJ, Lim T. MDCT evaluation of intimal defects in intramural hematoma of the aorta: initial findings and follow-up. *Int J Cardiovasc Imaging* 2010;26(Suppl 2):295-302.
- [35] Schlatter T, Aurio J, Marcheix B, Lebbadi M, Marachet MA, Dang-Tran KD *et al.* Type B intramural hematoma of the aorta: evolution and prognostic value of intimal erosion. *J Vasc Interv Radiol* 2011;22:533-41.
- [36] Nishigami K, Tsuchiya T, Shono H, Horibata Y, Honda T. Disappearance of aortic intramural hematoma and its significance to the prognosis. *Circulation* 2000;102(19 Suppl 3):III243-7.
- [37] Jang YM, Seo JB, Lee YK, Chae EJ, Park SH, Kang JW *et al.* Newly developed ulcer-like projection (ULP) in aortic intramural haematoma on follow-up CT: is it different from the ULP seen on the initial CT? *Clin Radiol* 2008;63:201-6.
- [38] Hata N, Tanaka K, Imaizumi T, Ohara T, Ohba T, Shinada T *et al.* Clinical significance of pleural effusion in acute aortic dissection. *Chest* 2002;121:825-30.
- [39] Tristano AG, Tairouz Y. Painless right hemorrhagic pleural effusions as presentation sign of aortic dissecting aneurysm. *Am J Med* 2005;118:794-5.
- [40] Kitai T, Kaji S, Yamamoto A, Tani T, Kinoshita M, Ehara N *et al.* Detection of intimal defect by 64-row multidetector computed tomography in patients with acute aortic intramural hematoma. *Circulation* 2011;124(11 Suppl):S174-8.
- [41] Bosma MS, Quint LE, Williams DM, Patel HJ, Jiang Q, Myles JD. Ulcerlike projections developing in noncommunicating aortic dissections: CT findings and natural history. *AJR Am J Roentgenol* 2009;193:895-905.
- [42] Quint LE, Williams DM, Francis IR, Monaghan HM, Sonnad SS, Patel S *et al.* Ulcerlike lesions of the aorta: imaging features and natural history. *Radiology* 2001;218:719-23.
- [43] Wu MT, Wang YC, Huang YL, Chang RS, Li SC, Yang P *et al.* Intramural blood pools accompanying aortic intramural hematoma: CT appearance and natural course. *Radiology* 2011;258:705-13.
- [44] Iyer VS, Mackenzie KS, Tse LW, Abraham CZ, Corriveau MM, Obrand DI *et al.* Early outcomes after elective and emergent endovascular repair of the thoracic aorta. *J Vasc Surg* 2006;43:677-83.
- [45] Grimm M, Loewe C, Gottardi R, Funovics M, Zimpfer D, Rodler S *et al.* Novel insights into the mechanisms and treatment of intramural hematoma affecting the entire thoracic aorta. *Ann Thorac Surg* 2008;86:453-6.
- [46] Manning BJ, Dias N, Manno M, Ohlander T, Malina M, Sonesson B *et al.* Endovascular treatment of acute complicated type B dissection: morphological changes at midterm follow-up. *J Endovasc Ther* 2009;16:466-74.
- [47] Bischoff MS, Geisbüsch P, Peters AS, Hyhlik-Dürr A, Böckler D. Penetrating aortic ulcer: defining risks and therapeutic strategies. *Herz* 2011;36:498-504.
- [48] Geisbüsch P, Kotelis D, Weber TF, Hyhlik-Dürr A, Kauczor HU, Böckler D. Early and midterm results after endovascular stent graft repair of penetrating aortic ulcers. *J Vasc Surg* 2008;48:1361-8.
- [49] Scharrer-Pamler R, Kotsis T, Kapfer X, Gorich J, Orend KH, Sunder-Plassmann L. Complications after endovascular treatment of thoracic aortic aneurysms. *J Endovasc Ther* 2003;10:711-8.
- [50] Dake MD. Aortic intramural haematoma: current therapeutic strategy. *Heart* 2004;90:375-8.
- [51] Chen FH, Shim WH, Chang BC, Park SJ, Won JY, Lee DY. False aneurysms at both ends of a descending thoracic aortic stent-graft: complication after endovascular repair of a penetrating atherosclerotic ulcer. *J Endovasc Ther* 2003;10:249-53.
- [52] Murgo S, Dussaussois L, Golzarian J, Cavenaile JC, Abada HT, Ferreira J *et al.* Penetrating atherosclerotic ulcer of the descending thoracic aorta: treatment by endovascular stent-graft. *Cardiovasc Intervent Radiol* 1998;21:454-8.
- [53] Kato N, Hirano T, Ishida M, Shimono T, Cheng SH, Yada I *et al.* Acute and contained rupture of the descending thoracic aorta: treatment with endovascular stent-grafts. *J Vasc Surg* 2003;37:100-5.
- [54] Brinster DR. Endovascular repair of the descending thoracic aorta for penetrating atherosclerotic ulcer disease. *J Card Surg* 2009;24:203-8.
- [55] Vilacosta I, San Román JA, Aragoncillo P, Ferreirós J, Mendez R, Graupner C *et al.* Penetrating atherosclerotic aortic ulcer: documentation by transeophageal echocardiography. *J Am Coll Cardiol* 1998;32:83-9.
- [56] Hirst AE Jr, Barbour BH. Dissecting aneurysm with hemopericardium; report of a case with healing. *N Engl J Med* 1958;258:116-20.
- [57] Coady MA, Rizzo JA, Elefteriades JA. Pathologic variants of thoracic aortic dissections. Penetrating atherosclerotic ulcers and intramural hematomas. *Cardiol Clin* 1999;17:637-57.

- [58] Cooke JP, Kazmier FJ, Orszulak TA. The penetrating aortic ulcer: pathologic manifestations, diagnosis, and management. *Mayo Clin Proc* 1988;63:718-25.
- [59] Stanson AW, Kazmier FJ, Hollier LH, Edwards WD, Pairolero PC, Sheedy PF *et al.* Penetrating atherosclerotic ulcers of the thoracic aorta: natural history and clinicopathologic correlations. *Ann Vasc Surg* 1986;1:15-23.
- [60] Cho KR, Stanson AW, Potter DD, Cherry KJ, Schaff HV, Sundt TM III. Penetrating atherosclerotic ulcer of the descending thoracic aorta and arch. *J Thorac Cardiovasc Surg* 2004;127:1393-401.
- [61] Hayashi H, Matsuoka Y, Sakamoto I, Sueyoshi E, Okimoto T, Hayashi K *et al.* Penetrating atherosclerotic ulcer of the aorta: imaging features and disease concept. *Radiographics* 2000;20:995-1005.
- [62] Kazerooni EA, Bree RL, Williams DM. Penetrating atherosclerotic ulcers of the descending thoracic aorta: evaluation with CT and distinction from aortic dissection. *Radiology* 1992;183:759-65.
- [63] Tittle SL, Lynch RJ, Cole PE, Singh HS, Rizzo JA, Kopf GS *et al.* Midterm follow-up of penetrating ulcer and intramural hematoma of the aorta. *J Thorac Cardiovasc Surg* 2002;123:1051-9.
- [64] Coady MA, Rizzo JA, Hammond GL, Pierce JG, Kopf GS, Elefteriades JA. Penetrating ulcer of the thoracic aorta: what is it? How do we recognize it? How do we manage it? *J Vasc Surg* 1998;27:1006-15.
- [65] Absi TS, Sundt TM III, Camillo C, Schuessler RB, Gutierrez FR. Penetrating atherosclerotic ulcers of the descending thoracic aorta may be managed expectantly. *Vascular* 2004;12:307-11.
- [66] Kos X, Bouchard L, Otaï P, Chabbert V, Chemla P, Soula P *et al.* Stent-graft treatment of penetrating thoracic aortic ulcers. *J Endovasc Ther* 2002;9 (Suppl 2):1125-31.
- [67] Demers P, Miller DC, Mitchell RS, Kee ST, Chagonjian L, Dake MD. Stent-graft repair of penetrating atherosclerotic ulcers in the descending thoracic aorta: mid-term results. *Ann Thorac Surg* 2004;77:81-6.
- [68] Eggebrecht H, Herold U, Schmermund A, Lind AY, Kuhnt O, Martini S *et al.* Endovascular stent-graft treatment of penetrating aortic ulcer: results over a median follow-up of 27 months. *Am Heart J* 2006;151:530-6.
- [69] Brinster DR, Wheatley GH III, Williams J, Ramaiah VG, Diethrich EB, Rodriguez-Lopez JA. Are penetrating aortic ulcers best treated using an endovascular approach? *Ann Thorac Surg* 2006;82:1688-91.
- [70] Dalainas I, Nano G, Medda M, Bianchi P, Casana R, Ramponi F *et al.* Endovascular treatment of penetrating aortic ulcers: mid-term results. *Eur J Vasc Endovasc Surg* 2007;34:74-8.
- [71] Piffaretti G, Tozzi M, Lomazzi C, Rivolta N, Riva F, Maida S *et al.* Penetrating ulcers of the thoracic aorta: results from a single-centre experience. *Am J Surg* 2007;193:443-7.
- [72] Gottardi R, Zimpfer D, Funovics M, Schoder M, Lammer J, Wolner E *et al.* Mid-term results after endovascular stent-graft placement due to penetrating atherosclerotic ulcers of the thoracic aorta. *Eur J Cardiothorac Surg* 2008;33:1019-24. Erratum in: *Eur J Cardiothorac Surg* 2014;45:210.
- [73] Mestres G, Rodriguez R, Garcia-Madrid C, Montaña X, Burrel M, Cruz LF *et al.* Endovascular treatment of penetrating aortic ulcers: mid-term follow-up. *Rev Esp Cardiol* 2012;65:54-9.
- [74] Botta L, Buttazzi K, Russo V, Parlapiano M, Gostoli V, Di Bartolomeo R *et al.* Endovascular repair for penetrating atherosclerotic ulcers of the descending thoracic aorta: early and mid-term results. *Ann Thorac Surg* 2008;85:987-92.
- [75] Patel HJ, Williams DM, Upchurch GR Jr, Dasika NL, Deeb GM. The challenge of associated intramural hematoma with endovascular repair for penetrating ulcers of the descending thoracic aorta. *J Vasc Surg* 2010;51:829-35.
- [76] Girn HR, McPherson S, Nicholson T, Mavor AI, Homer-Vanniasinkam S, Gough MJ. Short series of emergency stent-graft repair of symptomatic penetrating thoracic aortic ulcers (PTAU). *Vasc Med* 2009;14:123-8.