

European Journal of Cardio-thoracic Surgery 36 (2009) 595-597

EUROPEAN JOURNAL OF CARDIO-THORACIC SURGERY

www.elsevier.com/locate/ejcts

Case report

Transcatheter stent-valve implantation in a stenotic pulmonary conduit via a sub-xyphoidian access

Enrico Ferrari a,*, Christopher Sulzer b, Elena Rizzo c, Ludwig Karl von Segesser a

Department of Cardiovascular Surgery, University Hospital of Lausanne (CHUV), Lausanne, Switzerland
Department of Anaesthesia, University Hospital of Lausanne (CHUV), Lausanne, Switzerland
C Department of Radiology, University Hospital of Lausanne (CHUV), Lausanne, Switzerland

Received 31 March 2009; received in revised form 15 April 2009; accepted 27 April 2009; Available online 12 June 2009

Abstract

Patients who develop a severe stenosis in biological pulmonary conduits previously implanted for pulmonary outflow trunk reconstructions are treated either by surgical re-replacement, or by transcatheter stent-valve implantation through a femoral vein access. A catheter-based sub-xyphoidian access through the right ventricle for stent-valve positioning in a pulmonary conduit has rarely been proposed. We describe the case of a 20-year-old man who underwent a pulmonary trunk reconstruction for a congenital pulmonary valve dysplasia and a few years later developed a stenosis in the pulmonary conduit. He was successfully treated with a 23 mm Edwards Sapien[©] stent-valve implantation in pulmonary position, through an unusual right ventricular, sub-xyphoidian access and without contrast medium injections and pleura opening.

© 2009 European Association for Cardio-Thoracic Surgery. Published by Elsevier B.V. All rights reserved.

Keywords: Transcatheter valve replacement; Pulmonary conduit; Valve stenosis

1. Introduction

The stenosis is a severe complication following surgery for pulmonary outflow trunk reconstruction with biological conduits, as human cryopreserved homografts or bovine jugular veins (Contegra®, Medtronic, Minneapolis, USA). The re-operation for pulmonary conduit replacement under resternotomy and cardiopulmonary bypass remains a high-risk procedure with consistent morbidity and mortality [1]. The arrival of new stent-valves has been heralded as an important change in concepts and, recently, the use of transcatheter techniques for pulmonary valve replacement through the femoral vein (Melody® valve, Medtronic, Minneapolis, USA) has become routine in specialised cardiac care units [2-4]. In spite of that, there are a few limitations related to the use of this device in the presence of vena cava filters, femoral vein thrombosis/stenosis or very large pulmonary conduits (Melody[®] valve limited to 22 mm). Moreover, the positioning of catheter-based valves requires the injection of contrast medium which is nephro-toxic at high concentration. A subxyphoidian access for transcatheter valve implantation

2. Case report

We hospitalised a 20-year-old man who underwent, 5 years earlier, open heart surgery for pulmonary trunk reconstruction (Contegra® conduit 22 mm, Medtronic, Minneapolis, USA) in a congenital stenotic pulmonary valve dysplasia plus a concomitant interventricular defect closure. He was symptomatic for dyspnoea, fever and fatigue and we made the diagnosis of conduit stenosis plus sub-acute endocarditis; the trans-oesophageal echocardiogram (TEE) showed a pulmonary peak gradient of 45 mmHg and a thick and dystrophic pulmonary valve with vegetations. The sub-acute endocarditis was treated conservatively with intravenous antibiotics and 8 weeks later, the vegetation disappeared, but the patient developed a transitory antibiotic-related renal insufficiency. To decrease the operative risk and prevent an acute renal failure that could have occurred after cardiopulmonary bypass (in re-operation) or contrast medium employment (in trans-femoral approach), we decided for a subxyphoidian stent-valve implantation without contrast medium. We performed a pre-operative three-dimensional (3D) computed tomography scan to analyse the pulmonary

without contrast medium injections, can be a valid alternative in selected patients.

^{*} Corresponding author. Address: Department of Cardiovascular Surgery, Centre Hôpitalier Universitaire Vaudois (CHUV), 46, rue du Bugnon, CH-1011 Lausanne, Switzerland. Tel.: +41 79 310 1386; fax: +41 21 314 2278. E-mail address: enricoferrari@bluewin.ch (E. Ferrari).

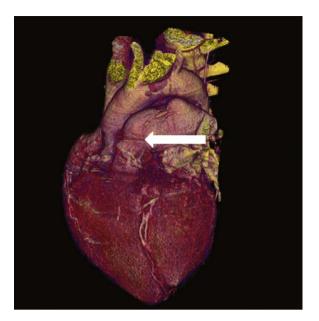

Fig. 1. A three-dimensional computer tomography scan showing the severe stenosis in the $Contegra^{\oplus}$ pulmonary conduit.

conduit. Coronary anomalies were not found (Fig. 1). The operation was carried out under general anaesthesia. Following our protocol for transcatheter valve implantation, a C-arm fluoroscopy, an intra-vascular ultrasound (IVUS) and a TEE were use to identify the landing zone. The surgical access was an uncommon sub-xyphoidian approach: the scar of the previous surgical intervention was extended for about 8 cm, with an incision under the xyphoid process. Then, the diaphragmatic face of the right ventricle was exposed and a pacemaker wire was fixed and tested for rapid pacing. A double 2/0 purse-string suture reinforced with pledgets was prepared in a zone of myocardium without coronary arteries. After heparinisation (100 UI kg^{-1}), a guide wire and an 11 French sheet were introduced into the right ventricle, towards the pulmonary trunk, and an IVUS probe (nine French) was guided over-the-wire into the right ventricle and across the pulmonary valve. Once the stenosis and the pulmonary bifurcation were identified, we marked the zone, under fluoroscopy, with metal markers, as reported for endovascular aorta repairs [5,6]. Then, we performed a pulmonary valvuloplasty and a 23 mm Edwards Sapien® valve implantation (Edwards Lifescience, Irvine, CA, USA). The entire procedure was carried out without contrast medium injections and the result was excellent (Fig. 2); the TEE confirmed low gradients and absence of paravalvular leakage. The postoperative recovery was uneventful and the patient was discharged after 10 days.

3. Discussion

Surgery for right ventricular outflow tract reconstruction is necessary in case of pulmonary atresia and Tetralogy of Fallot, common arterial trunk and Rastelli operation in great vessels transposition and ventricular septal defect with pulmonary stenosis. However, although the survival of

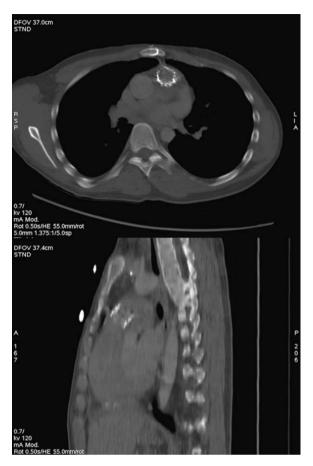

Fig. 2. A control computer tomography scan showing the implanted stent-valve (Sapien® valve, Edwards, Irvine, CA, USA) in the stenotic pulmonary conduit.

biological conduits is improving, re-operations are quite common and they still involve morbidity and mortality. Trans-femoral pulmonary valve replacement is emerging as an alternative option and recent reports have confirmed good short- and mid-term results [3,7-9]. The right ventricular sub-xyphoidian access seems a valid alternative in case of inaccessibility to the iliac/femoral vein axes, but it requires the exclusive use of Edwards Sapien® stentvalves and needs more surgery when compared to the full percutaneous trans-femoral access. However, the Sapien® valve is available in bigger diameters (23 mm and 26 mm) and the indication can be extended to more adult patients with larger conduits. Moreover the sub-xyphoidian access is a full intra-pericardial procedure and could be strongly indicated in case of severe respiratory disease. In this report, the patient was suffering from a stenosed pulmonary conduit and we decided on a right ventricular sub-xyphoidian access. The procedure required less than two and a half hours, the pleura were never opened and the patient was extubated immediately after surgery. We did not use a pulmonary pre-stenting (recommended for Melody® valve implantation) and we have never used contrast medium: our present policy is to reduce (or avoid) the amount of contrast medium employed during endograft or stent-valve implantation and, as already demonstrated, the IVUS seems the ideal tool for this purpose [5,6]. In conclusion, transcatheter pulmonary valve replacement through a sub-xyphoidian access is feasible and can be performed without contrast medium injections and pleura opening.

References

- [1] Morales DL, Zafar F, Arrington KA, Gonzalez SM, McKenzie ED, Heinle JS, Fraser Jr CD. Repeat sternotomy in congenital heart surgery: no longer a risk factor. Ann Thorac Surg 2008;86(September (3)):897–902.
- [2] Bonhoeffer P, Boudjemline Y, Saliba Z, Hausse AO, Aggoun Y, Bonnet D, Sidi D, Kachaner J. Transcatheter implantation of a bovine valve in pulmonary position: a lamb study. Circulation 2000;102(7):813—6.
- [3] Coats L, Tsang V, Khambadkone S, van Doorn C, Cullen S, Deanfield J, de Leval MR, Bonhoeffer P. The potential impact of percutaneous pulmonary valve stent implantation on right ventricular outflow tract re-intervention. Eur J Cardiothorac Surg 2005;27(April (4)):536–43.

- [4] Attmann T, Jahnke T, Quaden R, Boening A, Muller-Hulsbeck S, Cremer J, Lutter G. Advances in experimental percutaneous pulmonary valve replacement. Ann Thorac Surg 2005;80(September (3)):969-75.
- [5] Marty B, Tozzi P, Ruchat P, Haesler E, von Segesser LK. Systematic and exclusive use of intravascular ultrasound for endovascular aneurysm repair—the Lausanne experience. Interact Cardiovasc Thorac Surg 2005;4(June (3)):275–9.
- [6] von Segesser LK, Marty B, Ruchat P, Bogen M, Gallino A. Routine use of intravascular ultrasound for endovascular aneurysm repair: angiography is not necessary. Eur J Vasc Endovasc Surg 2002;23(June (6)):537–42.
- [7] Khambadkone S, Bonhoeffer P. Percutaneous implantation of pulmonary valves. Expert Rev Cardiovasc Ther 2003;1(November (4)):541–8.
- [8] Rodés-Cabau J, Houde C, Perron J, Benson LN, Pibarot P. Delayed improvement in valve hemodynamic performance after percutaneous pulmonary valve implantation. Ann Thorac Surg 2008;85(May (5)):1787—8.
- [9] Lurz P, Coats L, Khambadkone S, Nordmeyer J, Boudjemline Y, Schievano S, Muthurangu V, Lee TY, Parenzan G, Derrick G, Cullen S, Walker F, Tsang V, Deanfield J, Taylor AM, Bonhoeffer P. Percutaneous pulmonary valve implantation: impact of evolving technology and learning curve on clinical outcome. Circulation 2008;117(April 15 (15)):1964—72.