

Quantitative Three-Dimensional Wall Motion Analysis Predicts Ischemic Region Size and Location

SUSAN L. HERZ,¹ TAKUYA HASEGAWA,² AMGAD N. MAKARYUS,³ KATHERINE M. PARKER,⁴
SHUNICHI HOMMA,² JIE WANG,² and JEFFREY W. HOLMES⁵

¹Department of Biomedical Engineering, Columbia University, New York, NY, USA; ²Department of Medicine, Columbia University, New York, NY, USA; ³Department of Medicine, North Shore University Hospital, Manhasset, NY, USA;

⁴Department of Biomedical Engineering, University of Virginia, Charlottesville, VA, USA; and ⁵Departments of Biomedical Engineering and Medicine and Robert M. Berne Cardiovascular Research Center, University of Virginia, Charlottesville, VA, USA

(Received 26 October 2009; accepted 16 December 2009; published online 13 January 2010)

Associate Editor Eric M. Darling oversaw the review of this article.

Abstract—Stress echocardiography is an important screening test for coronary artery disease. Currently, cardiologists rely on visual analysis of left ventricular (LV) wall motion abnormalities, which is subjective and qualitative. We previously used finite-element models of the regionally ischemic left ventricle to develop a wall motion measure, 3DFS, for predicting ischemic region size and location from real-time 3D echocardiography (RT3DE). The purpose of this study was to validate these methods against regional blood flow measurements during regional ischemia and to compare the accuracy of our methods to the current state of the art, visual scoring by trained cardiologists. We acquired RT3DE images during 20 brief (<2 min) coronary occlusions in dogs and determined ischemic region size and location by microsphere-based measurement of regional perfusion. We identified regions of abnormal wall motion using 3DFS and by blinded visual scoring. 3DFS predicted ischemic region size well (correlation $r^2 = 0.64$ against microspheres, $p < 0.0001$), reducing error by more than half compared to visual scoring ($8 \pm 9\%$ vs. $19 \pm 14\%$, $p < 0.05$), while localizing the ischemic region with equal accuracy. We conclude that 3DFS is an objective, quantitative measure of wall motion that localizes acutely ischemic regions as accurately as wall motion scoring while providing superior quantification of ischemic region size.

Keywords—Cardiac mechanics, Coronary artery disease, Echocardiography, Ischemia, Regional blood flow.

INTRODUCTION

Analysis of left ventricular regional wall motion during stress echocardiography has proved to be a useful predictor of coronary artery disease^{2,22,26,27} and clinical prognosis.^{3,9,17,19,33} Visual analysis provides little quantitative information, is dependent on the level of experience of the observer,^{23,29} and is subject to high inter-observer variability.⁸ Quantitative analysis of cardiac images provides a more objective and accurate approach to diagnosis¹⁶; unfortunately, quantitative analysis of left ventricular wall motion has been limited by technical issues, particularly the well-known problem of centroid definition.^{21,31}

Real-time three-dimensional echocardiography (RT3DE) is well suited for quantification of LV volume, mass, and function,^{5–7,10,14,15,20,25,28,32} and for identifying regional wall motion abnormalities during exercise or pharmacological stress that indicate the presence of coronary artery disease.^{1,18,24,30,34} RT3DE can be obtained quickly during the critical time period after exercise before the heart rate drops, yet provides complete LV visualization. The wealth of information contained in such fully four-dimensional (3D plus time) cardiac images will not benefit clinical practice, however, until clinically useful quantitative information can be extracted from the datasets and presented in a simple and straightforward way within a few minutes. We previously utilized finite-element models of the regionally ischemic left ventricle to develop methods for quantifying and displaying LV wall motion and for estimating the size and location of an ischemic region based on changes in wall motion from baseline.¹¹ The purpose of this study was to validate

Address correspondence to Jeffrey W. Holmes, Departments of Biomedical Engineering and Medicine and Robert M. Berne Cardiovascular Research Center, University of Virginia, Health System, Box 800759, Charlottesville, VA 22908, USA. Electronic mail: holmes@virginia.edu

these methods against regional blood flow measurements during regional ischemia and to compare the accuracy of our methods to the current state of the art, visual wall motion scoring by trained cardiologists.

METHODS

Experimental Protocol

This experiment was performed under a research protocol approved by Columbia University's Institutional Animal Care and Use Committee. Anesthesia was induced with propofol (4–8 mg/kg i.v.) in five dogs with an average body weight of 25 ± 2.5 kg. The dogs were intubated and anesthesia was maintained using inhaled isoflurane (1.5–2.5%). Two micromanometer-tipped pressure catheters (Millar Instruments, Houston, TX) were inserted through the right and left carotid arteries and positioned to measure aortic and left ventricular pressures. A lateral thoracotomy was performed and the pericardium was opened and sutured to the chest wall to expose and support the left ventricle. Sutures were placed around the left anterior descending (LAD) and left circumflex (LCx) coronary arteries or their branches at proximal and distal sites.

Baseline apical RT3D echocardiograms were acquired using a Philips iE33 ultrasound system (Philips Medical Systems, Andover, MA). A silicone gel standoff (Aquaflex, Parker Laboratories, Fairfield, NJ) was placed between the ultrasound probe and the apex of the heart. Prior to the first occlusion, baseline hemodynamic data were recorded while baseline microspheres were injected into a left atrial catheter and reference blood samples were taken from a catheter positioned in the descending aorta. Distal LCx and LAD occlusions were performed in random order, followed by proximal occlusions. RT3DE images were acquired immediately prior to the occlusion and after 60–90 s of occlusion. Just prior to two minutes of occlusion, the suture was released from the artery and the dog was allowed to recover for at least 10 min. Prior to each subsequent occlusion, intermediate baseline images and hemodynamic data were obtained. At the conclusion of the experiment, dogs were euthanized by overdose injection of pentobarbital sodium (98–118 mg/kg) and phenytoin (12–15 mg/kg).

Assessment of Regional Myocardial Blood Flow

At baseline and during each occlusion, colored microspheres (Dye-Trak, Triton Technology Inc., San Diego, CA, 6 million spheres in 2 mL) were injected into the left atrial catheter and blood was sampled from the aortic catheter (7 mL/min for 2 min) to allow

measurement of regional blood flow. After each experiment, the heart was removed and sectioned into 60 blocks (Fig. 1) and regional myocardial blood flow was determined for each block using standard methods for quantification of colored microspheres.¹³ The ischemic tissue fraction was calculated as the fraction of myocardial segments with 50% or more reduction in blood flow compared to remote nonischemic regions in the basal septum. Regional blood flow was displayed on either a circumferential polar map (Fig. 1c) or a Hammer projection map (Fig. 1d), with ischemic regions shaded gray (50–75% reduction) or black (>75% reduction). The Hammer map is created by opening the LV along the mid-septum and displaying it in 2D using an area-preserving projection. This map provides a true representation of the surface area of the LV¹²; for example, regions at the base of the LV are shown in the correct scale on the Hammer map, while the basal regions occupy more area than equally sized mid-ventricular or apical regions on the circumferential polar map.

Quantitative Wall Motion Analysis

The RT3D echocardiograms were exported to CD and segmented using Tomtec 4D LV-Analysis software version 2.0 (Tomtec Imaging Systems, Unterschleissheim, Germany). With three initial contours drawn by the user, this software semi-automatically detects the LV endocardial border. Manual editing of the endocardial border was required. The final endocardial surface data were exported and analyzed using custom software written in Matlab (Mathworks, Natick, MA). The endocardial data were transformed into a cardiac coordinate system using three anatomical landmarks selected at end diastole and end systole: the apex, base and middle of the septum. This cardiac coordinate system translates and rotates with the heart, with axes directed parallel to the base-apex axis (x_1), through the mid-septum (x_2), and through the posterior wall (x_3) from an origin located 1/3 of the distance from the base to the apex along the LV long axis.

Surfaces were fit through the data in prolate spheroidal coordinates as previously described, providing a compact mathematical representation of the LV (Fig. 2).¹¹ Briefly, in this elliptical coordinate system, μ represents a longitudinal angular coordinate, θ a circumferential angular coordinate, and $\lambda = \lambda(\mu, \theta)$ a coordinate along an arc from the central axis, roughly analogous to a radius in spherical coordinates. The focal length of the coordinate system was set to $(2/3 \text{ of the base-apex distance})/\cosh(1)$ to scale the fitting problem, and data points were projected along lines of constant μ and θ onto an undeformed ellipsoidal mesh ($\lambda = 1$) composed of 64 bicubic Hermite elements

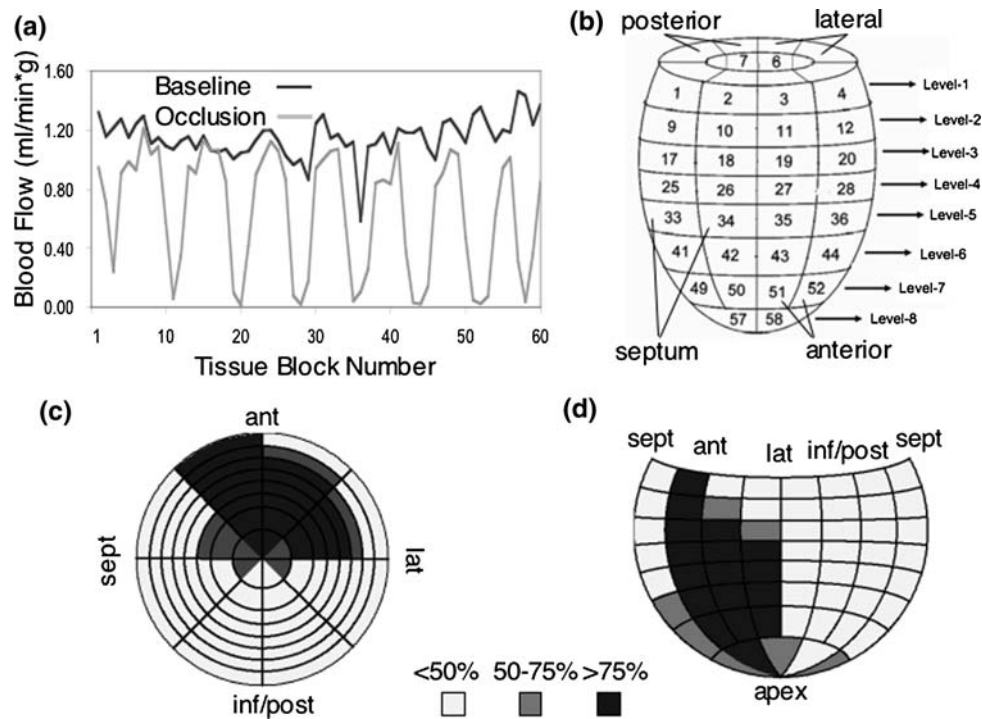

FIGURE 1. Blood flow analysis methods demonstrated for proximal LAD occlusion. (a) Baseline and occlusion blood flow levels measured from colored microspheres in 60 blocks of myocardium. (b) Diagram showing location of myocardial tissue blocks. (c) Circumferential polar map displaying 50–75% reduction in blood flow from baseline in gray and >75% reduction in black. (d) A Hammer map of regional blood flow for the same example.

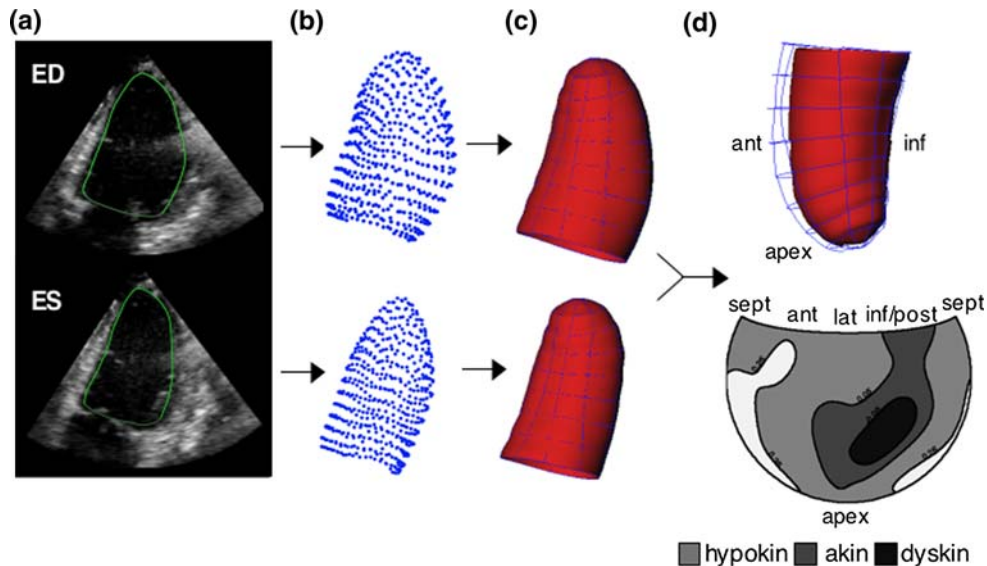

FIGURE 2. Wall motion analysis methods demonstrated for one dog during distal LCx occlusion. (a) Apical 2 chamber view of the 3D echocardiogram at end diastole (ED) and at end systole (ES); there is little motion in the inferior wall from ED to ES. (b) Data points outlining the left ventricular endocardial border at ED and ES as exported from Tomtec. (c) Surfaces fitted through the data to provide a compact representation of the left ventricle. (d) Endocardial surfaces (top) at ED (wireframe) and at ES (solid surface) and three-dimensional fractional shortening (3DFS) displayed on a Hammer projection map (bottom) confirm reduced motion in the inferior wall (white = normal, 3DFS > 25%; light gray = hypokinesis, 3DFS: 5–25%; dark gray = akinesis, 3DFS: –5% to 5%; black = dyskinesis, 3DFS < –5%). In this open-chest anesthetized dog, much of the LV is hypokinetic even outside the ischemic region.

(8 circumferential and 8 longitudinal). This projection converted the fitting problem from 3D to 1D, allowing the surface to be fitted to the points by minimizing the least squares error in λ .

LV cavity volume was computed as the volume enclosed by the fitted surface. Three-dimensional fractional shortening (3DFS) was computed by comparing the position of the endocardial surface as reflected in the prolate spheroidal coordinate λ at end diastole (ED) and end systole (ES): $3DFS = (\lambda_{ED} - \lambda_{ES})/\lambda_{ED}$.¹¹ To account for reduced baseline function present in open-chest, anesthetized animals, 3DFS measured during each occlusion was subtracted from that measured at the preceding baseline. This measurement, $\Delta 3DFS$, was defined as abnormal if there was a 10% or greater reduction in 3DFS from baseline. $\Delta 3DFS$ was displayed using a Hammer projection map, with normal $\Delta 3DFS$ shaded white and abnormal $\Delta 3DFS$ shaded gray (10–20%) or black (>20%). The abnormal area fraction (AAF) was computed as the fraction of the surface area of the LV with abnormal wall motion.

Visual Wall Motion Analysis

Wall motion scoring was performed on standard 2D views selected from the 3D dataset by two trained cardiologists blinded to the experimental condition, using a 16-segment model.¹⁶ We used the scoring system recommended by the American Society of Echocardiography (ASE)—normal or hyperkinesis 1, hypokinesis 2, akinesis 3, dyskinesis 4—and scored each segment in 2 views per ASE guidelines.¹⁶ In most cases, the scores from the two views agreed; in the remaining cases we averaged the scores from the two views to obtain a final score for the segment. To account for depressed baseline function in the open-chest dogs, the change in visual scores from baseline was calculated by subtracting the wall motion scores from the preceding baseline image. LV segments with no reduction in wall motion scores were displayed as white and segments with reduced scores from baseline were shaded gray (−1) or black (−2) on Hammer projection or circumferential polar maps. The AAF was computed as the fraction of the LV segments with reduced wall motion scores.

Evaluation of Predicted Ischemic Region Size and Location

In order to test the ability of $\Delta 3DFS$ and wall motion scoring to predict ischemic region size, we examined the correlation between the AAF determined by $\Delta 3DFS$ or segment scoring and the ischemic tissue fraction quantified from colored microspheres, as well as the absolute error in predicting ischemic region size

for each occlusion. To test the accuracy of predictions of ischemic region location, we compared the fraction of the endocardial surface that was correctly classified as ischemic or non-ischemic based on $\Delta 3DFS$ or visual scoring. $\Delta 3DFS$, visual scores, and blood flow levels were divided into normal and abnormal ($\Delta 3DFS < 0.1$, change in visual score > 0 , and 50% or more reduction in blood flow) and were compared at $> 40,000$ points on the LV endocardial surface. Each point was classified as true positive (TP), true negative (TN), false positive (FP) or false negative (FN). The fraction of the LV surface area with an incorrect prediction was calculated for each occlusion as $(FP + FN)/\text{total area}$.

Statistical Analysis

All values are reported as mean \pm SD. Linear regressions of AAF computed from $\Delta 3DFS$ or wall motion scores against the size of ischemic region as determined by colored microspheres were performed using GraphPad InStat (GraphPad Software, San Diego, CA). Changes in hemodynamic variables were assessed using one-way ANOVA with Dunnett post-tests where appropriate to compare all values to baseline. The absolute error in prediction of ischemic region size and location for $\Delta 3DFS$ and each cardiologist were compared using repeated measures ANOVA with Bonferroni-corrected post-tests between $\Delta 3DFS$ and each cardiologist.

RESULTS

A total of 20 transient occlusions (<2 min) were performed, four occlusions in each of the five dogs studied. One distal LAD occlusion was excluded from further analysis because the baseline 3D image immediately preceding that occlusion was of poor quality; the other nineteen occlusions had satisfactory 3D image quality. Hemodynamic data obtained at baseline and during the occlusions are listed in Table 1. As expected, coronary occlusion significantly depressed left ventricular function (end-systolic pressure, $p < 0.05$; ejection fraction, $p < 0.01$). Hemodynamic data also confirmed a reasonable degree of return to baseline between occlusions (data not shown); ANOVA across the four baseline runs acquired over the course of the study (one before each occlusion) showed no significant trends with time for any of the parameters in Table 1.

Assessment of Regional Myocardial Blood Flow

Regional blood flow quantification for a typical proximal LAD occlusion is shown in Fig. 1. Blood

TABLE 1. Hemodynamic parameters at baseline and during transient coronary occlusion of the coronary arteries indicated.

Variable	Baseline	Distal LAD	Proximal LAD	Distal LCx	Proximal LCx
LV EDP (mmHg)	9.9 ± 4.3	11.4 ± 3.2	13.9 ± 2.0	13.6 ± 2.9	13.6 ± 2.1
LV ESP (mmHg)	77.6 ± 6.6	71.0 ± 6.0	57.8 ± 8.9*	63.7 ± 9.7*	57.9 ± 4.2*
HR (bpm)	95 ± 5	90 ± 4	91 ± 7	95 ± 9	93 ± 10
EDV (mL)	46.3 ± 6.2	47.1 ± 4.2	52.2 ± 8.8	52.5 ± 2.4	51.1 ± 9.2
ESV (mL)	24.6 ± 3.4	27.9 ± 2.9	35.5 ± 7.0*	32.9 ± 2.4	34.2 ± 7.2*
EF (%)	47 ± 3	41 ± 2	32 ± 4*	37 ± 4*	33 ± 5*
CO (L/min)	2.1 ± 0.3	1.7 ± 0.2	1.5 ± 0.3	1.9 ± 0.3	1.6 ± 0.4

Values are mean ± SD ($n = 4$ for baseline and distal LAD, 5 for other occlusions). LV = left ventricle; EDP = end-diastolic pressure; ESP = end-systolic pressure; HR = heart rate; EDV = end-diastolic volume; ESV = end-systolic volume; EF = ejection fraction; CO = cardiac output.

* Indicates significantly different from baseline by ANOVA and Dunnett post-test.

flow levels were severely reduced in the anterior wall as shown in the graph of blood flow levels (Fig. 1a) and in the blood flow maps (Figs. 1c and 1d). Microsphere analysis revealed ischemia (perfusion < 50% of control segments) in 38% of the left ventricular wall for this example. Across all occlusions studied, the range of ischemic region sizes by microsphere analysis was 0–43%, with a mean size of $6 \pm 6\%$ for distal LAD occlusions, $27 \pm 7\%$ for proximal LAD occlusions, $25 \pm 14\%$ for distal LCx occlusions, and $40 \pm 3\%$ for proximal LCx occlusions.

Quantitative and Visual Wall Motion Analysis

Figure 3 illustrates the results of quantitative wall motion analysis and visual scoring for distal left circumflex occlusion in one dog. During this occlusion, blood flow was severely reduced in the posterolateral wall (Fig. 3a, gray and black regions) in an area representing 33% of the left ventricle by mass. Wall motion was reduced in the posterolateral wall, as shown in the map of $\Delta 3DFS$ (Fig. 3b, gray and black regions); the quantitative analysis revealed >10% reduction in 3DFS on 34% of the LV endocardial surface, providing excellent quantitative agreement with blood flow data. Visual wall motion scoring results from both cardiologists showed reduced scores relative to baseline in the posterolateral wall but also in other segments (Figs. 3c–3f); in this case wall motion scoring significantly overestimated ischemic region size, placing it between 50% (8/16 segments) and 56% (9/16) of the left ventricle.

Prediction of Ischemic Region Size and Location

Our previously published finite element simulations predicted that the fraction of the endocardial surface displaying abnormal 3DFS should be linearly related

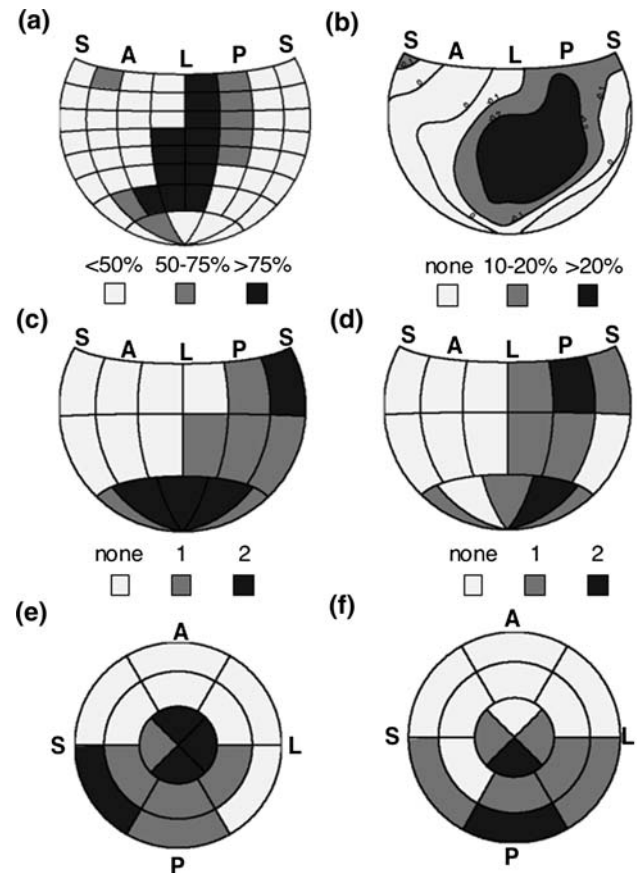

FIGURE 3. Analysis of data from one dog with distal left circumflex occlusion. (a) Map of regional blood flow distribution; regions with normal blood flow are shown in white and regions with more than 50% reduction in blood flow from baseline are shaded gray and black. (b) Map of changes in 3DFS from baseline; regions with more than 10% reduction in 3DFS from baseline are shaded gray and black. (c–f) Changes in wall motion scores from baseline by two trained cardiologists are displayed on Hammer projection maps (c, d) and polar circumferential maps (e, f); white indicates no change from baseline, gray and black regions with reduced wall motion scores from baseline. S = septum; A = anterior; L = lateral; P = posterior.

to the fraction of myocardium that is ischemic, above a threshold ischemic region size of about 7% of the left ventricle¹¹; data from those simulations are re-plotted in Fig. 4a for comparison with the experimental results reported here. The fraction of the endocardium with more than 10% reduction in 3DFS from baseline ($\Delta 3DFS < -0.10$) correlated well with ischemic tissue fraction as measured by colored microspheres (Fig. 4b), and the regression line had a slope near 1 ($r^2 = 0.64$, slope = 0.90, $p < 0.0001$). Consistent with model predictions, three of the four smallest occlusions produced little wall motion abnormality. The fraction of endocardial segments with reduced wall motion scores from visual analysis also correlated with the ischemic tissue fraction (Figs. 4c and 4d; $r^2 = 0.41$,

slope = 0.89, $p = 0.002$, and $r^2 = 0.61$, slope = 1.73, $p < 0.0001$). However, the slope and intercept of the regression lines for the two cardiologists were very different.

While quantitative analysis and visual scoring both produced ischemic region size estimates that correlated with ischemic tissue fraction, the size estimates derived from quantitative analysis were much more accurate (Fig. 5, dark gray bars), reducing error by more than half (3DFS error 0.079 ± 0.087 , cardiologist 1 0.188 ± 0.127 , cardiologist 2 0.197 ± 0.155 , $p < 0.05$ for 3DFS vs. both cardiologists). $\Delta 3DFS$ and visual scoring showed similar accuracy in predicting ischemic region location (Fig. 5, light gray bars, $p < 0.05$ for 3DFS vs. cardiologist 1 only).

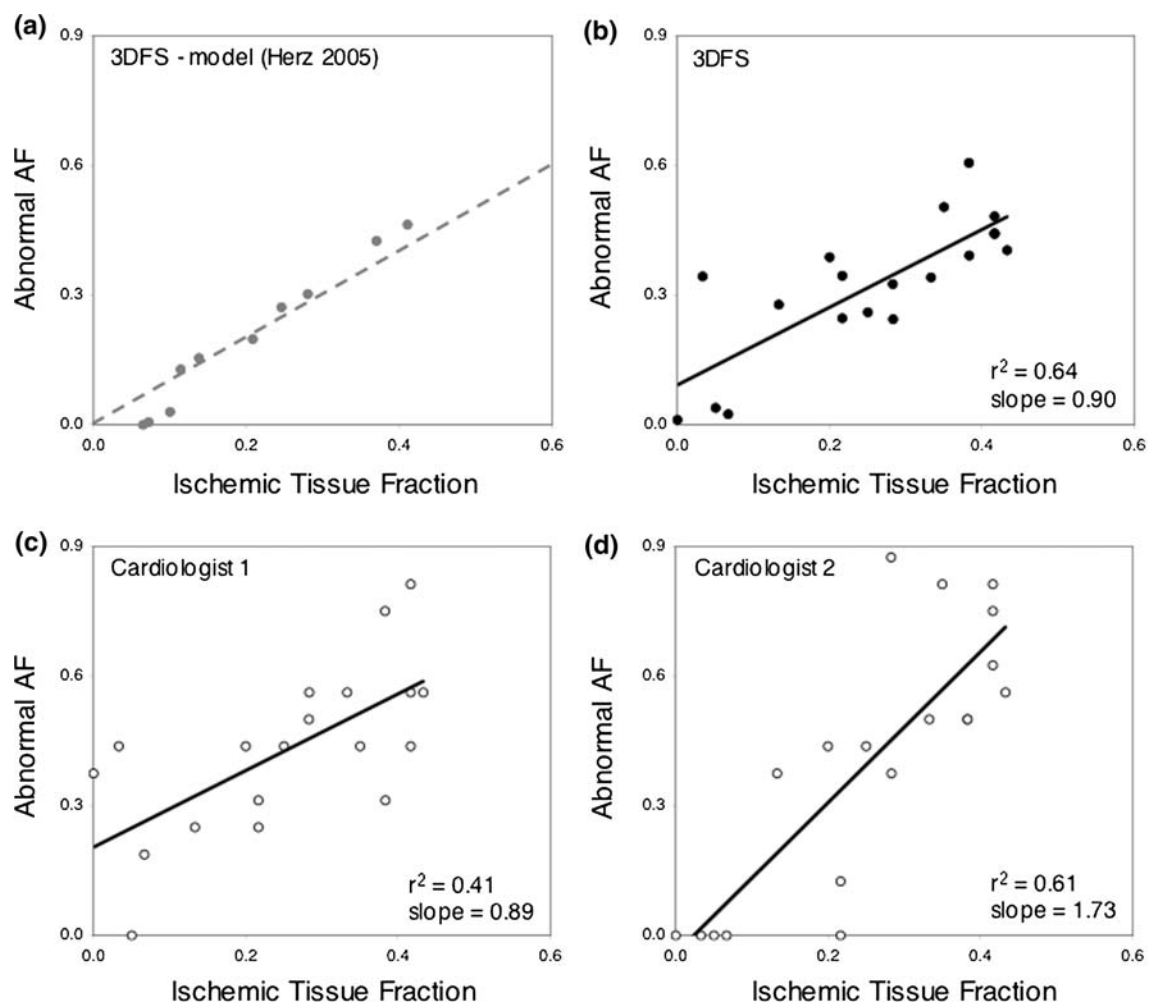

FIGURE 4. Ischemic region size prediction. (a) Relationship between size of wall motion abnormality identified by 3DFS (abnormal area fraction, AF) and simulated ischemic region size in model analysis reported previously in Herz *et al.*¹¹; dotted line shows line of identity ('perfect' prediction). (b) Analysis of 19 brief experimental coronary occlusions in open-chest anesthetized dogs confirmed a close relationship between size of wall motion abnormality identified by 3DFS and true ischemic region size by microsphere-based blood flow measurement. (c, d) The predictions of ischemic region size based on the fraction of the endocardial surface with reduced wall motion scores assigned by two cardiologists also correlated significantly with ischemic region size assessed by microspheres.

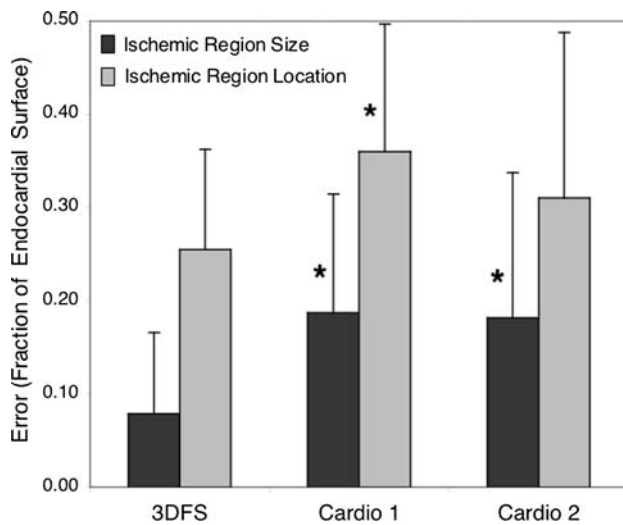

FIGURE 5. Comparison of error in predicting ischemic region size and location from Δ 3DFS vs. wall motion scoring. Quantitative analysis using Δ 3DFS provided a significant reduction in error for predicting ischemic region size compared to wall motion scoring by both cardiologists and for localizing the ischemic region compared to wall motion scoring by one of the two cardiologists. * $p < 0.05$ compared to 3DFS; error bars indicate SD.

DISCUSSION

Clinical management of cardiac patients relies heavily on quantitative measures such as blood pressure, cholesterol levels, and ejection fraction; such measures are essential for risk stratification and in developing treatment guidelines. While ejection fraction is a valuable quantitative measure of global left ventricular (LV) function, standard echocardiographic assessment of regional LV function (wall motion analysis) remains qualitative, primarily because quantitative analysis of LV wall motion has been limited by technical issues such as the well-known problem of centroid definition.^{21,31} The overall goal of our work is therefore to develop robust methods for quantification of LV wall motion. The purpose of the present study was to test a novel measure of wall motion, 3D fractional shortening (3DFS), which we developed for the specific purpose of predicting the size of an acutely ischemic region. We validated 3DFS-based predictions of the size and location of experimentally induced ischemic regions against regional blood flow measurements. The change in 3DFS from baseline (Δ 3DFS) predicted ischemic region size better than visual scoring by trained cardiologists, while identifying the location of ischemic regions with the same accuracy as visual scoring.

Prediction of Ischemic Region Size

We initially designed and tested 3DFS on computer simulations of acute ischemia with the goal of

predicting ischemic region size.¹¹ In these computational modeling studies, the fraction of the endocardial surface displaying abnormal 3DFS was linearly related to the fraction of myocardium that was ischemic, suggesting that 3DFS could be used to estimate the size of acutely ischemic regions (Fig. 4a).¹¹ In the present study, we confirmed that Δ 3DFS-predicted ischemic region size correlated well with true ischemic region size across a range of experimental coronary occlusions (Fig. 4b), as predicted by our original computer simulation.¹¹ Our computer simulation also predicted an inability to detect very small ischemic regions due to tethering to adjacent non-ischemic myocardium, a finding confirmed in three small occlusions performed here. This may reflect a fundamental limitation of wall motion analysis; in our computer models, we could detect smaller ischemic regions using circumferential strain but not using wall motion or wall thickening. When compared to the current state of the art, visual scoring by trained cardiologists, Δ 3DFS provided a more accurate estimate of ischemic region size (Fig. 5).

Prediction of Ischemic Region Location

The ability to predict the location of the ischemic region was similar among Δ 3DFS and two trained cardiologists. The error in prediction of ischemic region location was higher than the error in prediction of ischemic region size (Fig. 5); this is primarily because the measure of error for ischemic region location was particularly stringent. For example, a misregistration of the predicted and true ischemic region will produce false-negative classification of the endocardial surface on one side of the ischemic region and false-positive classification on the opposite side, essentially counting the error twice.

Benefits of 3D Analysis

The use of RT3DE offers several advantages over 2D imaging. For example, the reduced imaging time^{1,18} is crucial for exercise stress echocardiography, when the entire heart must be scanned rapidly at peak heart rate. Our novel technique takes advantage of the entire 3D geometry of the heart visible in RT3DE as opposed to individual slices through the image, allowing for continuous measurement of wall motion throughout the entire LV rather than at a few discrete locations. However, the most important advantage of RT3D for this work was the fact that the entire LV is visible in the image, enabling new solutions to the problem of defining a centroid as a reference system for wall motion analysis.^{21,31} Using anatomical landmarks that are less affected by regional wall motion abnormalities than a centroid, such as the center of the mitral valve

orifice, to register the position of the endocardial surface through time has been shown to be more reliable than selecting a centroid.⁴

Adjustment for Reduced Baseline Function

In this experiment, opening the chest and administering anesthesia resulted in depressed baseline function. To account for depressed baseline function, we subtracted wall motion measured in preceding baseline images from that obtained in occlusion images. In addition to accounting for reduced baseline function in this experiment, $\Delta 3DFS$ provides a mathematical approach for comparing subsequent image datasets, and is capable of identifying subtle changes that might go unnoticed when viewing images side by side. The ability to account for reduced baseline function is clinically relevant for patients with heart failure or those who have had previous infarction. Our approach may also prove useful for evaluating follow-up studies and for comparing images obtained at rest and stress during stress echocardiography.

Analysis Time

Offline image analysis required approximately 15 min to trace the endocardial border for each data set and an additional 2 min for computing $\Delta 3DFS$. Visual wall motion scoring took approximately 10–15 min for each data set. Therefore, routine computation of 3DFS is already practical with a similar time investment to visual scoring. It is important to note that for assessment of ischemic region size as in this study, only two images (end diastole and end systole) must be traced. Other applications of quantitative wall motion analysis that are of clinical interest, such as the measurement of mechanical synchrony, require data from the full cardiac cycle, doubling the time required for editing the endocardial border using present software. As 3D image quality improves and software for detecting the endocardial border becomes more refined, the amount of time for image analysis will continue to decrease.

Limitations and Sources of Error

The largest sources of error and variability in our quantitative analysis are manual tracing of endocardial contours and selection of anatomic landmarks. In a preliminary study on 20 clinical RT3D images, we examined the repeatability of these two aspects as well as the sensitivity of our analysis to landmark selection. Repeat tracing of the end-diastolic endocardial surface by an experienced user after an average delay of 6 months resulted in an RMS difference in lambda of

9.4%. Repeat selection of landmarks after 6 months resulted in an average shift in the apical and basal landmarks of 4.6 and 5.3 mm (5.8 and 6.8% of LV long axis length) respectively. These landmark shifts translated to an RMS difference in lambda of 19.5%, suggesting that controlling variability in landmark selection should be our primary focus moving forward. Sensitivity analysis showed that our endocardial surface fits are more sensitive to shifts in the apical than basal landmark, which may increase variability in the setting of apical bulging or distortion. Future studies will include a full examination of inter-observer variability on a large clinical dataset. At present, we note only that the success of our analysis in predicting ischemic region size in this study suggests that an experienced user can select landmarks and identify the endocardial border with sufficient accuracy to provide useful quantitative information using our approach, even in situations where the ischemic region involves the left ventricular apex.

In this study, we focused on testing $\Delta 3DFS$ to determine its capability to predict the size and location of ischemic regions. However, ischemia was induced via total occlusion of various coronary arteries, creating a mismatch between regional oxygen supply and demand by reducing regional blood flow. In clinical stress echocardiography, the mismatch between oxygen supply and demand arises primarily from increasing demand rather than decreasing supply. Stress echocardiography may therefore induce subtler ischemia than produced in our study. Additional studies are needed to determine whether the accuracy of our methods for predicting ischemic region size depends on the severity of ischemia. We expect that both the $\Delta 3DFS$ threshold used to define “abnormal” wall motion and the specific relationship for predicting ischemic region size based on the size of the wall motion abnormality are likely to be different in closed chest humans and in the setting of enhanced overall ejection typical of exercise or dobutamine stress. For example, ischemic regions may demonstrate smaller increases in 3DFS than surrounding healthy myocardium during clinical stress testing, as opposed to the substantial decreases in 3DFS we observed during coronary occlusion in this study.

In this experiment, opening the chest and administering anesthesia resulted in depressed baseline function. The depressed baseline may have reduced the effectiveness of wall motion scoring in detecting ischemia, since some segments were hypokinetic at baseline; we attempted to compensate for this by identifying as ischemic only segments in which wall motion score worsened from baseline. Four temporary occlusions were performed in each dog, potentially altering baseline regional function over the course of the study. We acquired intermediate baseline images

and hemodynamic data prior to each occlusion and found no significant change in baseline ejection fraction or end-systolic pressure over the course of the study. These data suggest that the use of multiple brief temporary occlusions in each dog, instead of single occlusions in a much larger number of dogs, was a reasonable approach that did not strongly affect the results of this study.

CONCLUSION

The purpose of this study was to test the ability of our novel measure of wall motion, 3D fractional shortening (3DFS), to identify the size and location of an experimentally induced ischemic region by validating our methods against regional blood flow measurements. Across 19 occlusions with satisfactory image quality, the fraction of the LV with depressed 3DFS and the fraction of segments with reduced visual wall motion scores both correlated with the microsphere-indicated true ischemic region size (3DFS $r^2 = 0.64$, cardiologist 1 $r^2 = 0.44$, cardiologist 2 $r^2 = 0.67$). However, 3DFS predicted ischemic region size more accurately than wall motion scoring, reducing error by more than half (3DFS error 0.079 ± 0.087 , cardiologist 1 0.188 ± 0.127 , cardiologist 2 0.197 ± 0.155 , $p < 0.05$). 3DFS and wall motion scoring identified ischemic region location with equal accuracy. The methods for wall motion analysis presented here offer numerous advantages compared to currently available techniques including quantification of ischemic region size, fully 3D wall motion analysis, and elimination of the need for defining a centroid. We conclude that 3DFS is an objective, quantitative measure of wall motion that localizes acutely ischemic regions as accurately as visual wall motion scoring while providing superior quantification of ischemic region size. This quantitative approach to identifying regional ischemia in three-dimensional images has the potential to improve clinical screening for coronary artery disease.

ACKNOWLEDGMENT

This study was supported by an Established Investigator Award from the American Heart Association (JWH) and by NIH R01 HL085160 (JWH).

REFERENCES

- ¹Ahmad, M., T. Xie, M. McCulloch, G. Abreo, and M. Runge. Real-time three-dimensional dobutamine stress echocardiography in assessment of ischemia: comparison with two-dimensional dobutamine stress echocardiography. *J. Am. Coll. Cardiol.* 37(5):1303–1309, 2001.
- ²Armstrong, W. F., J. O'Donnell, T. Ryan, and H. Feigenbaum. Effect of prior myocardial infarction and extent and location of coronary disease on accuracy of exercise echocardiography. *J. Am. Coll. Cardiol.* 10(3):531–538, 1987.
- ³Biagini, E., A. Elhendy, J. J. Bax, A. F. Schinkel, and D. Poldermans. The use of stress echocardiography for prognostication in coronary artery disease: an overview. *Curr. Opin. Cardiol.* 20(5):386–394, 2005.
- ⁴Bjornstad, K., J. Maehle, S. Aakhus, H. G. Torp, L. K. Hatle, and B. A. Angelsen. Evaluation of reference systems for quantitative wall motion analysis from three-dimensional endocardial surface reconstruction: an echocardiographic study in subjects with and without myocardial infarction. *Am. J. Card. Imaging* 10(4):244–253, 1996.
- ⁵Caiani, E. G., C. Corsi, J. Zamorano, L. Sugeng, P. MacEneaney, L. Weinert, R. Battani, J. L. Gutierrez, R. Koch, L. Perez de Isla, V. Mor-Avi, and R. M. Lang. Improved semiautomated quantification of left ventricular volumes and ejection fraction using 3-dimensional echocardiography with a full matrix-array transducer: comparison with magnetic resonance imaging. *J. Am. Soc. Echocardiogr.* 18(8):779–788, 2005.
- ⁶Chuang, M. L., R. A. Parker, M. F. Riley, M. A. Reilly, R. B. Johnson, V. J. Korley, A. B. Lerner, and P. S. Douglas. Three-dimensional echocardiography improves accuracy and compensates for sonographer inexperience in assessment of left ventricular ejection fraction. *J. Am. Soc. Echocardiogr.* 12(5):290–299, 1999.
- ⁷Corsi, C., R. M. Lang, F. Veronesi, L. Weinert, E. G. Caiani, P. MacEneaney, C. Lamberti, and V. Mor-Avi. Volumetric quantification of global and regional left ventricular function from real-time three-dimensional echocardiographic images. *Circulation* 112(8):1161–1170, 2005.
- ⁸Dolan, M. S., K. Riad, A. El-Shafei, S. Puri, K. Tamirisa, M. Bierig, J. St Vrain, L. McKinney, E. Havens, K. Habermehl, L. Pyatt, M. Kern, and A. J. Labovitz. Effect of intravenous contrast for left ventricular opacification and border definition on sensitivity and specificity of dobutamine stress echocardiography compared with coronary angiography in technically difficult patients. *Am. Heart J.* 142(5):908–915, 2001.
- ⁹Elhendy, A., D. W. Mahoney, B. K. Khandheria, T. E. Paterick, K. N. Burger, and P. A. Pellikka. Prognostic significance of the location of wall motion abnormalities during exercise echocardiography. *J. Am. Coll. Cardiol.* 40(9):1623–1629, 2002.
- ¹⁰Gopal, A. S., Z. Shen, P. M. Sapin, A. M. Keller, M. J. Schnellbaecher, D. W. Leibowitz, O. O. Akinboboye, R. A. Rodney, D. K. Blood, and D. L. King. Assessment of cardiac function by three-dimensional echocardiography compared with conventional noninvasive methods. *Circulation* 92(4):842–853, 1995.
- ¹¹Herz, S. L., C. M. Ingrassia, S. Homma, K. D. Costa, and J. W. Holmes. Parameterization of left ventricular wall motion for detection of regional ischemia. *Ann. Biomed. Eng.* 33(7):912–919, 2005.
- ¹²Hunter, P. J., and B. H. Smaill. The analysis of cardiac function: a continuum approach. *Prog. Biophys. Mol. Biol.* 52(2):101–164, 1988.
- ¹³Kowallik, P., R. Schulz, B. D. Guth, A. Schade, W. Paffhausen, R. Gross, and G. Heusch. Measurement of

- regional myocardial blood flow with multiple colored microspheres. *Circulation* 83(3):974–982, 1991.
- ¹⁴Kuhl, H. P., M. Schreckenberger, D. Rulands, M. Katoh, W. Schafer, G. Schummers, A. Bucker, P. Hanrath, and A. Franke. High-resolution transthoracic real-time three-dimensional echocardiography: quantitation of cardiac volumes and function using semi-automatic border detection and comparison with cardiac magnetic resonance imaging. *J. Am. Coll. Cardiol.* 43(11):2083–2090, 2004.
 - ¹⁵Kuo, J., B. Z. Atkins, K. A. Hutcheson, and O. T. von Ramm. Left ventricular wall motion analysis using real-time three-dimensional ultrasound. *Ultrasound Med. Biol.* 31(2):203–211, 2005.
 - ¹⁶Lang, R. M., M. Bierig, R. B. Devereux, F. A. Flachskampf, E. Foster, P. A. Pellikka, M. H. Picard, M. J. Roman, J. Seward, J. S. Shanewise, S. D. Solomon, K. T. Spencer, M. S. Sutton, and W. J. Stewart. Recommendations for chamber quantification: a report from the American Society of Echocardiography's Guidelines and Standards Committee and the Chamber Quantification Writing Group, developed in conjunction with the European Association of Echocardiography, a branch of the European Society of Cardiology. *J. Am. Soc. Echocardiogr.* 18(12):1440–1463, 2005.
 - ¹⁷Marcovitz, P. A., V. Shayna, R. A. Horn, A. Hepner, and W. F. Armstrong. Value of dobutamine stress echocardiography in determining the prognosis of patients with known or suspected coronary artery disease. *Am. J. Cardiol.* 78(4):404–408, 1996.
 - ¹⁸Matsumura, Y., T. Hozumi, K. Arai, K. Sugioka, K. Ujino, Y. Takemoto, H. Yamagishi, M. Yoshiyama, and J. Yoshikawa. Non-invasive assessment of myocardial ischaemia using new real-time three-dimensional dobutamine stress echocardiography: comparison with conventional two-dimensional methods. *Eur. Heart J.* 26(16):1625–1632, 2005.
 - ¹⁹Moller, J. E., G. S. Hillis, J. K. Oh, G. S. Reeder, B. J. Gersh, and P. A. Pellikka. Wall motion score index and ejection fraction for risk stratification after acute myocardial infarction. *Am. Heart J.* 151(2):419–425, 2006.
 - ²⁰Mor-Avi, V., L. Sugeng, L. Weinert, P. MacEneaney, E. G. Caiani, R. Koch, I. S. Salgo, and R. M. Lang. Fast measurement of left ventricular mass with real-time three-dimensional echocardiography: comparison with magnetic resonance imaging. *Circulation* 110(13):1814–1818, 2004.
 - ²¹Pearlman, J. D., R. D. Hogan, P. S. Wiske, T. D. Franklin, and A. E. Weyman. Echocardiographic definition of the left ventricular centroid. I. Analysis of methods for centroid calculation from a single tomogram. *J. Am. Coll. Cardiol.* 16(4):986–992, 1990.
 - ²²Pellikka, P. A., V. L. Roger, J. K. Oh, F. A. Miller, J. B. Seward, and A. J. Tajik. Stress echocardiography. Part II. Dobutamine stress echocardiography: techniques, implementation, clinical applications, and correlations. *Mayo Clin. Proc.* 70(1):16–27, 1995.
 - ²³Picano, E., F. Lattanzi, A. Orlandini, C. Marini, and A. L'Abbate. Stress echocardiography and the human factor: the importance of being expert. *J. Am. Coll. Cardiol.* 17(3):666–669, 1991.
 - ²⁴Pulervitz, T., K. Hirata, Y. Abe, R. Otsuka, S. Herz, K. Okajima, Z. Jin, M. R. Di Tullio, and S. Homma. Feasibility of using a real-time 3-dimensional technique for contrast dobutamine stress echocardiography. *J. Am. Soc. Echocardiogr.* 19(5):540–545, 2006.
 - ²⁵Sapin, P. M., G. B. Clarke, A. S. Gopal, M. D. Smith, and D. L. King. Validation of three-dimensional echocardiography for quantifying the extent of dyssynergy in canine acute myocardial infarction: comparison with two-dimensional echocardiography. *J. Am. Coll. Cardiol.* 27(7):1761–1770, 1996.
 - ²⁶Sawada, S. G., D. S. Segar, T. Ryan, S. E. Brown, A. M. Dohan, R. Williams, N. S. Fineberg, W. F. Armstrong, and H. Feigenbaum. Echocardiographic detection of coronary artery disease during dobutamine infusion. *Circulation* 83(5):1605–1614, 1991.
 - ²⁷Segar, D. S., S. E. Brown, S. G. Sawada, T. Ryan, and H. Feigenbaum. Dobutamine stress echocardiography: correlation with coronary lesion severity as determined by quantitative angiography. *J. Am. Coll. Cardiol.* 19(6):1197–1202, 1992.
 - ²⁸Takuma, S., T. Ota, T. Muro, T. Hozumi, R. Sciacca, M. R. Di Tullio, D. K. Blood, J. Yoshikawa, and S. Homma. Assessment of left ventricular function by real-time 3-dimensional echocardiography compared with conventional noninvasive methods. *J. Am. Soc. Echocardiogr.* 14(4):275–284, 2001.
 - ²⁹Vlassak, I., D. N. Rubin, J. A. Odabashian, M. J. Garcia, L. M. King, S. S. Lin, J. K. Drinko, A. J. Morehead, D. L. Prior, C. R. Asher, A. L. Klein, and J. D. Thomas. Contrast and harmonic imaging improves accuracy and efficiency of novice readers for dobutamine stress echocardiography. *Echocardiography* 19(6):483–488, 2002.
 - ³⁰Walimbe, V., M. Garcia, O. Lalude, J. Thomas, and R. Shekhar. Quantitative real-time 3-dimensional stress echocardiography: a preliminary investigation of feasibility and effectiveness. *J. Am. Soc. Echocardiogr.* 20(1):13–22, 2007.
 - ³¹Wiske, P. S., J. D. Pearlman, R. D. Hogan, T. D. Franklin, and A. E. Weyman. Echocardiographic definition of the left ventricular centroid. II. Determination of the optimal centroid during systole in normal and infarcted hearts. *J. Am. Coll. Cardiol.* 16(4):993–999, 1990.
 - ³²Yao, J., Q. L. Cao, N. Masani, A. Delabays, G. Magni, P. Acar, C. Laskari, and N. G. Pandian. Three-dimensional echocardiographic estimation of infarct mass based on quantification of dysfunctional left ventricular mass. *Circulation* 96(5):1660–1666, 1997.
 - ³³Yao, S. S., E. Qureshi, A. Syed, and F. A. Chaudhry. Novel stress echocardiographic model incorporating the extent and severity of wall motion abnormality for risk stratification and prognosis. *Am. J. Cardiol.* 94(6):715–719, 2004.
 - ³⁴Zwas, D. R., S. Takuma, S. Mullis-Jansson, A. Fard, H. Chaudhry, H. Wu, M. R. Di Tullio, and S. Homma. Feasibility of real-time 3-dimensional treadmill stress echocardiography. *J. Am. Soc. Echocardiogr.* 12(5):285–289, 1999.