

Risk factors for reoperation after relief of congenital subaortic stenosis[☆]

Ali Dodge-Khatami^{a,*}, Michael Schmid^a, Valentin Rousson^b, Margrit Fasnacht^c,
Carsten Doell^d, Urs Bauersfeld^c, René Prêtre^a

^a Division of Congenital Cardiovascular Surgery, University Children's Hospital, University of Zurich, Steinwiesstrasse 75, CH-8032 Zurich, Switzerland

^b Statistical Unit, Institute for Social and Preventive Medicine, University of Lausanne, Lausanne, Switzerland

^c Division of Pediatric Cardiology, University Children's Hospital, University of Zurich, Zurich, Switzerland

^d Division of Pediatric Intensive Care, University Children's Hospital, University of Zurich, Zurich, Switzerland

Received 12 September 2007; received in revised form 20 January 2008; accepted 30 January 2008; Available online 7 March 2008

Abstract

Background: Congenital subaortic stenosis entails a lesion spectrum, ranging from an isolated obstructive membrane, to complex tunnel narrowing of the left outflow associated with other cardiac defects. We review our experience with this anomaly, and analyze risk factors leading to restenosis requiring reoperation. **Methods:** From 1994 to 2006, 58 children (median age 4.3 years, range 7 days–13.7 years) underwent primary relief of subaortic stenosis. Patients were divided into simple lesions ($n = 43$) or complex stenosis ($n = 15$) associated with other major cardiac defects. Age, pre- and postoperative gradient over the left outflow, associated aortic or mitral valve insufficiency, chromosomal anomalies, arteria lusoria, and operative technique (membrane resection (22) vs associated myectomy (34) vs Konno (2)) were analyzed as risk factors for reoperation (Kaplan–Meier, Cox regression). **Results:** There was no operative mortality. Median follow-up spanned 2.7 years (range 0.1–10), with one late death at 4 months. Reoperation was required for recurrent stenosis in 11 patients (19%) at 2.6 years (range 0.3–7.5) after initial surgery. Risk factors for reoperation included complex subaortic stenosis ($p = 0.003$), younger age ($p = 0.012$), postoperative residual gradient ($p = 0.019$), and the presence of an arteria lusoria ($p = 0.014$). For simple lesions, no variable achieved significance for stenosis recurrence. **Conclusions:** Surgical relief of congenital subaortic stenosis, even with complex defects, yields excellent results. Reoperation is not infrequent, and should be anticipated with younger age at operation, complex defects, residual postoperative gradient, and an arteria lusoria. Myectomy concomitant to membrane resection, even in simple lesions, does not provide enhanced freedom from reoperation, and should be tailored to anatomic findings.

© 2008 European Association for Cardio-Thoracic Surgery. Published by Elsevier B.V. All rights reserved.

Keywords: Congenital; Subaortic stenosis; Reoperation

1. Introduction

Subaortic stenosis is a relatively rare congenital heart defect, representing 1–2% of all congenital anomalies. The lesion entails a spectrum, ranging from an isolated discrete subaortic membrane in up to 70% of cases [1], to its diffuse form with tunnel-like near obliteration of the left ventricular outflow tract (LVOT), which is more commonly associated with other complex congenital heart defects. Although the immediate surgical results are satisfactory, even in the presence of associated complex defects, recurrence of left ventricular outflow tract stenosis is frequent, but the reasons are not fully understood. Also, the fate of pre-existing aortic

valve insufficiency (AI) or its occurrence after successful surgery is controversial. We reviewed our surgical results in the recent era, and analyzed the data for eventual risk factors leading to restenosis requiring reoperation.

2. Materials and methods

Permission to proceed with a retrospective review of anonymous patient data was approved by our hospital ethics committee, and patient/parent written consent was waived. Between 1994 and 2006, 58 consecutive children (median age 4.3 years, range 7 days–13.7 years) underwent primary relief of subaortic stenosis. Patients presented either with simple lesions ($n = 43$), namely an isolated subaortic membrane, with at most an associated mild unoperated coarctation of the aorta ($n = 1$), an atrial septal defect (ASD; $n = 5$) or ventricular septal defect (VSD; $n = 11$). The group with

[☆] Presented at the 21st Annual Meeting of the European Association for Cardio-thoracic Surgery, Geneva, Switzerland, September 16–19, 2007.

* Corresponding author. Tel.: +41 44 2668020; fax: +41 44 2668021.

E-mail address: ali.dodge-khatami@kispi.uzh.ch (A. Dodge-Khatami).

Table 1
Associated cardiovascular anomalies in both groups ($n = 58$)

Defect	Patients (n) Simple ($n = 43$)	Complex ($n = 15$)
Ventricular septal defect	11	6
Atrial septal defect	5	7
Patent ductus arteriosus	0	1
Coarctation	1	2
Interrupted aortic arch	0	7
Hypoplastic aortic arch	1	0
Shone's complex	0	2
Arteria lusoria	0	4

associated major cardiac defects ($n = 15$) represented the complex spectrum of the lesion. Details of associated lesions for both simple and complex groups are given in Table 1. Prior repair of coarctation of the aorta had been performed in 9 patients (16%), 6 of which were in the simple group, and 3 in the complex group. Patients developing LVOT obstruction following complete repair of atrio-ventricular septal defect or after ventricular septal defect closure were excluded. Patient demographics of age, pre- and immediate post-operative gradients over the left outflow as measured by transthoracic Duplex echocardiography in millimetres of Mercury (mmHg), associated aortic or mitral valve insufficiency (grade I–IV), chromosomal anomalies, and an associated arteria lusoria were studied. Preoperative aortic valve insufficiency was graded I–IV: 24 patients had no insufficiency, 8 had grade I, 23 grade II, 2 grade III, and 1 grade IV insufficiency. Patients presenting with mitral valve insufficiency included none ($n = 46$), grade I ($n = 2$), grade II ($n = 5$), grade III ($n = 3$) and grade IV ($n = 2$). Associated chromosomal anomalies were present in 9 patients (16%), and included 22q11 deletion syndrome ($n = 3$), trisomy 21 ($n = 2$), Biedl-Bardet syndrome ($n = 2$), Noonan syndrome ($n = 1$), and Williams-Beuren syndrome ($n = 1$). Operative technique was taken into consideration, namely a simple membrane resection ($n = 22$), with concomitant myectomy ($n = 34$), or a Konno repair ($n = 2$).

Surgery was performed with cardiopulmonary bypass, moderate hypothermia (28–32 °C), left ventricular venting, aortic cross-clamp and cold antegrade blood cardioplegia. After a longitudinal aortotomy extending into the non-coronary cusp of the aortic valve, transaortic valve membrane excision was performed using a combination of blunt and sharp dissection. An effort was made to remove all pathological tissue, including that encroaching on the aortic

and mitral valves. When necessary, concomitant wedge myectomy was performed of the interventricular septum, so as to properly visualize the left ventricular apex from within. In the simple group, concomitant myectomy was performed in 24/43 patients, and in the complex group, it was required in all but 2 neonates where the interventricular septum was judged too thin to allow muscle excision. Two other patients in the complex group with tunnel-like stenosis underwent a primary modified Konno-Vouhé procedure with an aortic valve-sparing technique. The aortotomy was closed, and eventual associated defects were addressed during rewarming, followed by discontinuation from bypass. With associated complex cardiac defects, deeper cooling to 26 °C was applied.

2.1. Statistical analysis

The endpoint of the study was the time to first reoperation. As potential risk factors, we considered preoperative pressure gradient (continuous), immediate postoperative pressure gradient (continuous), age (continuous), aortic valve insufficiency (grade 0–I vs grade II–IV), mitral valve insufficiency (grade 0 vs grade larger than 0), chromosomal anomalies (absent vs present), surgical technique (isolated membrane resection vs concomitant myectomy), arteria lusoria (absent vs present), and subaortic stenosis (simple vs complex). Strength of association and statistical significance between a risk factor and the endpoint were assessed using a hazard ratio and Cox regression. For the binary risk factors (such as surgical technique or subaortic stenosis), Kaplan–Meier curves were calculated. A p -value smaller than 0.05 was considered statistically significant. Initially, the entire cohort was analyzed ($n = 58$), and a Kaplan–Meier freedom from reoperation curve was calculated to distinguish between the complex and simple groups (Fig. 2). As the two groups are otherwise anatomically and physiologically different, the analysis as described above was repeated considering each group separately (simple; $n = 43$ and complex; $n = 15$). Note that in cases where no event occurred in small subgroups, it was technically not possible to estimate a hazard ratio using Cox regression (see Table 2).

3. Results

Preoperative systolic pressure gradients across the left ventricular outflow tract ranged from 5 to 120 mmHg

Table 2
Cox regression with hazard ratios (95% confidence intervals) of potential risk factors after analyzing the two groups simple and complex separately

	All ($n = 58$)	Simple ($n = 43$)	Complex ($n = 15$)
Simple vs complex	HR = 6.7 (1.9–23.9); $p = 0.003$		
Membrane resection vs myectomy	HR = 1.7 (0.5–5.9); $p = 0.40$	HR = 0.6 (0.1–3.7); $p = 0.60$	HR = 5.5 (0.6–48.3); $p = 0.12$
Arteria lusoria vs none	HR = 5.7 (1.4–22.7); $p = 0.014$	NA	HR = 2.4 (0.5–12.0); $p = 0.30$
Age at surgery (per year)	HR = 0.70 (0.53–0.93); $p = 0.012$	HR = 0.76 (0.56–1.05); $p = 0.10$	HR = 0.7 (0.32–1.52); $p = 0.37$
Chromosomal defects vs none	HR = 2.1 (0.6–7.2); $p = 0.26$	NA	HR = 1.5 (0.3–8.2); $p = 0.67$
Mitral valve insufficiency	HR = 0.4 (0.05–2.9); $p = 0.34$	HR = 0.9 (0.1–8.1); $p = 0.92$	NA
Aortic valve insufficiency	HR = 0.4 (0.1–1.6); $p = 0.19$	HR = 1.0 (0.2–6.3); $p = 1.0$	NA
Preoperative gradient (per mmHg)	HR = 1.004 (0.98–1.029); $p = 0.73$	HR = 0.999 (0.965–1.034); $p = 0.94$	HR = 1.001 (0.961–1.043); $p = 0.96$
Postoperative gradient (per mmHg)	HR = 1.052 (1.008–1.098); $p = 0.019$	HR = 1.011 (0.927–1.103); $p = 0.80$	HR = 1.022 (0.964–1.083); $p = 0.46$

HR: hazard ratio, NA: not applicable.

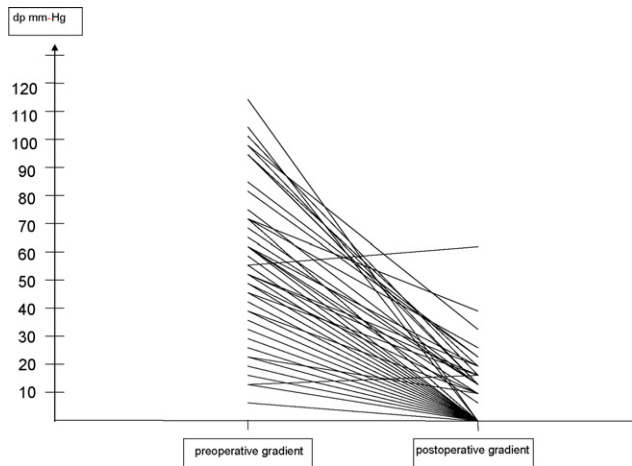

Fig. 1. Pre- and postoperative gradients across the left ventricular outflow tract for the entire cohort ($n = 58$).

(median 52 mmHg), and diminished to a median of 25 mmHg postoperatively (range 0–67 mmHg) as shown in Fig. 1.

There was no operative mortality. Median follow-up spanned 2.7 years (range 0.1–10), with one late death at 4 months. The late death followed a second reoperation in a patient with type B interrupted aortic arch, a hypoplastic aortic annulus, and subaortic stenosis. After an initial neonatal complete repair for IAA, VSD closure, fenestrated ASD closure and subaortic membrane resection with myectomy, the child required a first reoperation after two and a half months for a Konno septoplasty with commissurotomy of the bicuspid aortic valve. Finally, at 4 months, the patient required a second reoperation for a trileaflet reconstruction of the aortic valve and annular enlargement, followed by extracorporeal membrane oxygenation (ECMO). The infant died after 3 days of ECMO support from multi-organ failure.

One major postoperative complication included complete heart block requiring a pacemaker in one patient (1.7%). Reoperation was required for recurrent stenosis in 11 patients (19%) at 2.6 years (range 0.3–7.5) after initial surgery. The gradients measured across the left outflow tract indicating the need for reoperation ranged from 32 to 99 mmHg (mean 69 mmHg). Five reoperations were necessary in the simple group (5/43; 12%) and 6 in the complex group (6/15; 40%); Kaplan–Meier estimates of freedom from reoperation at 5 years were 92% for the simple group, and only 32% for the complex group ($p = 0.003$; Fig. 2). Reoperation consisted of repeat membrane resection, with concomitant myectomy in all but two cases, and was achieved without mortality. In two patients, the reoperation consisted of a modified Konno procedure with aortic valve tricuspidization and enlargement annuloplasty. After reoperation, gradients dropped to a mean of 19 mmHg (range 0–80 mmHg). Two patients needed a second reoperation, one of which survived without further restenosis at last follow-up, and the other died as described above.

The statistical relationship between various risk factors and time to first reoperation were analyzed using Cox regression. For the entire cohort, negative findings included preoperative pressure gradient across the LVOT (hazard ratio

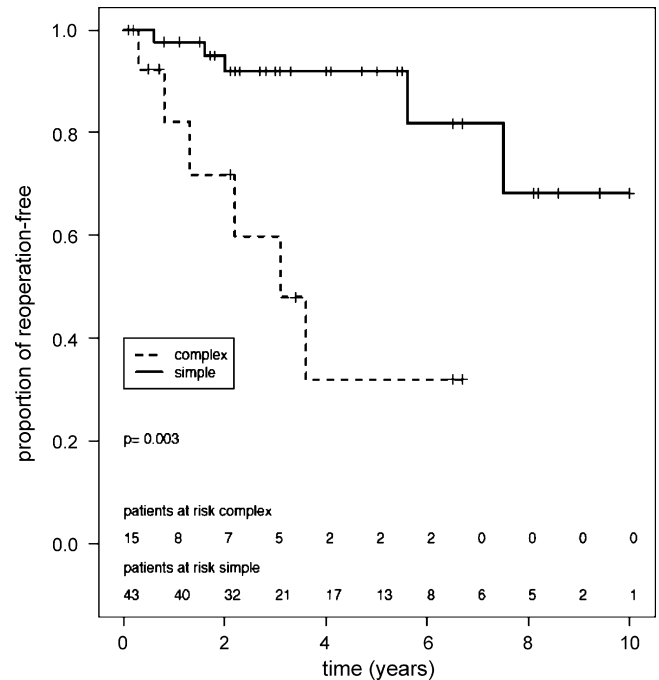

Fig. 2. Freedom from reoperation: simple vs complex subaortic stenosis.

1.004 per mmHg; $p = 0.73$), aortic valve insufficiency (hazard ratio 0.4; $p = 0.19$), mitral valve insufficiency (hazard ratio 0.4; $p = 0.34$), chromosomal anomalies (hazard ratio 2.1; $p = 0.26$), and surgical technique (isolated membrane resection vs concomitant myectomy (hazard ratio 1.7; $p = 0.40$). Risk factors for reoperation included complex defects (hazard ratio 6.7; $p = 0.003$; Fig. 2), immediate postoperative gradient (per mmHg; hazard ratio 1.052;

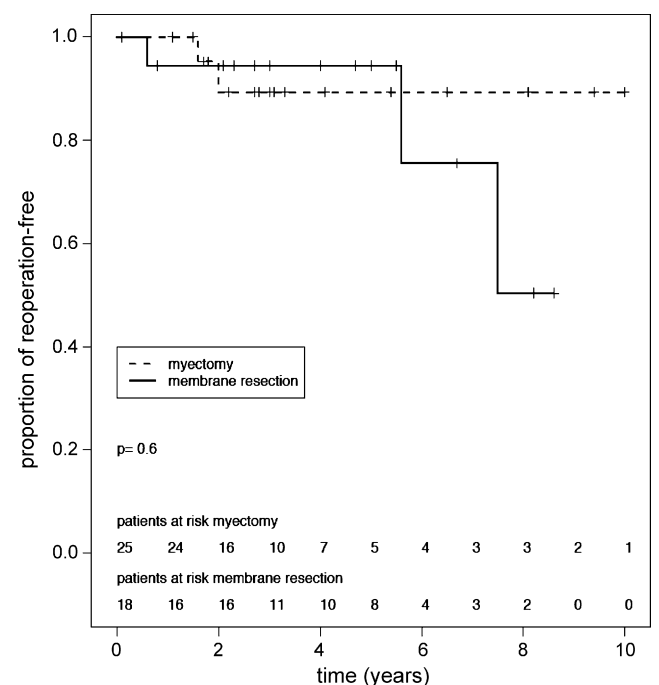

Fig. 3. Freedom from reoperation: membrane resection vs concomitant myectomy in patients with isolated membrane stenosis ($n = 43$).

$p = 0.019$), younger age (hazard ratio 0.7 per year; $p = 0.012$), and the presence of an arteria lusoria (hazard ratio 5.7; $p = 0.014$). The results of Cox regression with hazard ratios and 95% confidence intervals after analyzing the two groups separately are shown in Table 2. In summary, no variable was an independent risk factor for recurrence of stenosis leading to reoperation, either in the simple lesion group or in the complex stenosis group (Table 2).

In cases of isolated membrane subaortic stenosis ($n = 43$), concomitant myectomy provided a slightly better freedom from reoperation rate compared to membrane resection only, although this was not significant statistically (hazard ratio = 0.621; $p = 0.60$) (Fig. 3).

4. Discussion

Surgical results for the relief of isolated congenital subaortic stenosis are excellent in the short to mid-term, although recurrence is a concern and indicates long-term follow-up [2]. Recurrence of subaortic stenosis requiring reoperation is reported between 0 [3] and 28% [2,4,5], reflecting also our results (19%). The reasons for recurrence are poorly understood [6], mainly because the etiology of this lesion is still obscure, and it is still uncertain if the defect is indeed congenital, or acquired [2,4,7,8], since many patients develop stenosis at a later stage in life [3,9]. With complex stenosis and associated cardiac defects, the lesion appears very early on, so that a congenital nature seems plausible. The prognosis of surgical repair is probably more related to the morphologic type and complexity of subaortic stenosis and probably to associated defects, although recurrence of subaortic stenosis is even more of a concern, due to common associated multilevel obstruction and limitation of blood flow through the left outflow tract.

When analyzing the group as a whole, we found complex forms of subaortic stenosis, including tunnel-like stenosis, hypoplastic aortic annulus, mitral stenosis, and hypoplastic arch with coarctation, associated with other intracardiac defects, to be a risk factor for reoperation (hazard ratio 6.7; $p = 0.003$). Similar to our findings, Serraf et al. found tunnel-like stenosis associated with Shone's complex to be a univariate risk factor for operative mortality and recurrence rate [2]. Similarly, the presence of an arteria lusoria (aberrant right subclavian artery) was a risk factor for reoperation (hazard ratio 5.7; $p = 0.014$). Not surprisingly, all four patients with this anomaly were in the complex group, three of which required a reoperation. In these patients with duct-dependent systemic circulations, perfusion to the descending aorta distributes flow to the left subclavian artery and the aberrant right subclavian artery, and therefore antegrade flow through the aortic valve feeds only the remaining two carotid vessels. In this situation, the steal from antegrade proximal left-sided flow, compared to that with normal upper extremity vascular anatomy, potentially leads to underdevelopment of left-sided structures and multi-level stenosis, including the mitral valve, the left ventricle itself, the subaortic area, the aortic valve, and the ascending aorta and arch, giving the physiological substrate to Shone's complex. The presence of an arteria lusoria is more a surrogate of hypoplastic left-sided structures and

hindrance of left-sided forward flow. Probably due to the small sample size, the presence of an arteria lusoria was not a risk factor for reoperation in the complex lesions group, whereas there was only one patient with this anomaly in the simple group who had no reoperation, therefore it was technically not possible to perform the Cox regression in the simple group.

Considering the entire cohort, we found early age at operation to be an independent risk factor for reoperation (hazard ratio of 0.7 per year; $p = 0.012$). In patients with isolated membrane subaortic stenosis, age at initial surgery was not an independent risk factor for reoperation (hazard ratio = 0.76; $p = 0.10$). The relatively short time of median follow-up in our series may explain this finding, and longer follow-up could reveal progressive recurrence of the disease. Partially concurring with our findings are the results of Serraf et al. who found that an age younger than 5 years at initial surgery was a univariate risk factor for recurrence, although this was not confirmed in their multivariate analysis [2]. Brauner et al. also found a higher recurrence rate in younger patients [10]. Others advocate the benefits of early correction, stating that earlier removal of the subaortic membrane reduces recurrence and the risk of later aortic valve insufficiency [3,10–12].

Considered as a continuous variable, the preoperative gradient across the LVOT was not a predictive risk factor for later recurrence. Immediate residual postoperative gradient after resection of stenosis was a risk factor for reoperation when the entire cohort was considered ($p = 0.019$), but not when the complex lesions and isolated membrane resections were analyzed separately. Somewhat similar to our findings, others have found preoperative and early postoperative gradients to be significant predictors of late gradient [3,5,10]. Interestingly, they also found that early postoperative residual gradient was also the strongest predictor of mild or greater AI at mid-term follow-up, and conclude that a radical excision of all pathologic tissue including an aggressive myectomy may reduce the incidence of late AI. However, a higher incidence of complications with this approach is to be feared, namely complete heart block in 3.7% of those undergoing first time surgery for relief of subaortic stenosis, and a staggering 80% (4/5 patients) who underwent redo surgery for recurrent stenosis [3]. Post-operatively, it would seem intuitive that the lowest possible residual gradient or the absence thereof across the left outflow should be the goal of surgery, and would preclude recurrence.

The incidence of recurrence requiring reoperation is a source of controversy, with regards to the initial surgical technique employed. When considering the entire cohort we found no additional benefit from concomitant myectomy to membrane resection in terms of recurrence of stenosis or need for reoperation. When considering only the simple membrane lesions, concomitant myectomy to membrane resection showed only an improved trend with regards to freedom from reoperation, without achieving statistical significance (Fig. 3). Supporting our findings are the results of Serraf et al. [2], who agree that surgery does not alter the fundamental geometry of the left ventricular outflow, namely the anterior displacement of the interventricular septum into the left ventricle [4], or the more pronounced

left ventricular-aorta junction [2,13]. Some authors have found that a more aggressive approach is necessary, with systematic deep septal myectomy, thereby reducing the risk of recurrence and reoperation in their experience [3,4,10,14,15].

Although a genetic predisposition to subaortic stenosis has been postulated by some [16,17], partly due to abnormal aorto-septal geometry with a wider angle leading to increased shear stress and cellular proliferation [6], genetically known syndromes in our series showed no increase in prevalence with regards to this lesion, compared to a larger cohort of syndromal patients with other associated cardiac defects. Equally, although there was a tendency towards more reoperations in patients with chromosomal syndromes, we found no statistically significant difference with regards to risk of recurrence, neither when considering the entire cohort together, nor when analyzing the subgroups simple and complex defects separately. This finding is difficult to interpret, as there were five different syndromes grouped together as one variable, and larger numbers of patients in each syndrome may have skewed the results otherwise.

Aortic valve insufficiency may already be present at the time of operation, and in infants and children constitutes a surgical indication per se even in the absence of a significant gradient across the left outflow tract [4,18,19]. It may also appear years after successful surgery for subaortic stenosis [2,3,5], and in adult patients, appears to be even more prominent after surgical intervention, when compared to unoperated patients [9,20]. The latter authors conclude that in adults, 'prevention' of aortic regurgitation is not a criterion for surgery in patients without significant obstruction of the left outflow tract. We found no influence of gradient or preoperative AI on the occurrence of late aortic valve insufficiency, a finding also confirmed by other groups [2,10]. Also, Rohlicek et al. found that surgery had no influence on preexisting AI, or the occurrence of new AI after successful surgery, suggesting that surgery has little impact on the fate of the aortic valve [5]. Contrary to our findings, other authors report preoperative gradients to correlate with postoperative mild/moderate aortic valve insufficiency [3,5].

Limitations to the study are inherent to the retrospective nature of data retrieval. Also, the median follow-up time is relatively short, and stronger inferences could be made with longer follow-up, namely with regards to potential recurrence of subaortic stenosis and potentially a larger subgroup of patients eventually requiring reoperation.

In summary, excellent immediate surgical results are the rule with subaortic membrane resection, even with associated complex cardiac defects. Recurrence of LVOT obstruction is a frequent finding and gives reason for ongoing concern and close follow-up of patients with this lesion. Complex subaortic stenosis with associated cardiac defects is a risk factor for reoperation, compared to more simple forms of isolated membrane-type lesions. Systematic myectomy concomitant to simple membrane resection does not

decrease the rate of stenosis recurrence, either in isolated membrane lesions or in complex forms of tunnel-like obstruction where it is indicated, and should be tailored to individual anatomical findings.

References

- [1] Choi JY, Sullivan ID. Fixed subaortic stenosis: anatomical spectrum and nature of progression. *Br Heart J* 1991;65:280–6.
- [2] Serraf A, Zoghby J, Lacour-Gayet F, Houel R, Belli E, Galletti L, Planché C. Surgical treatment of subaortic stenosis: a seventeen-year experience. *J Thorac Cardiovasc Surg* 1999;117:669–78.
- [3] Parry AJ, Kovalchin JP, Suda K, McElhinney DB, Wudel J, Silverman NH, Reddy VM, Hanley FL. Resection of subaortic stenosis: can a more aggressive approach be justified? *Eur J Cardiothorac Surg* 1999;15: 631–8.
- [4] Lampros TD, Cobanoglu A. Discrete subaortic stenosis: an acquired heart disease. *Eur J Cardiothorac Surg* 1998;14:296–303.
- [5] Rohlicek CV, Font del Pino S, Hosking M, Miro J, Côté J-M, Finley J. Natural history and surgical outcomes for isolated discrete subaortic stenosis in children. *Heart* 1999;82:708–13.
- [6] Cilliers AM, Gewillig M. Rheology of discrete subaortic stenosis. *Heart* 2002;88:335–6.
- [7] Kitchiner D. Subaortic stenosis: still more questions than answers. Editorial. *Heart* 1999;82:647–8.
- [8] Cape EG, VanAuker MD, Sigfusson G, Tacy TA, del Nido PJ. Potential role of mechanical shear stress in the etiology of pediatric heart disease: septal shear stress in subaortic stenosis. *J Am Coll Cardiol* 1997;30:247–54.
- [9] Gersony WM. Editorial comment. Natural history of discrete subvalvular aortic stenosis: management implications. *JACC* 2001;38:843–5.
- [10] Brauner R, Laks H, Drinkwater DC, Shvarts O, Eghbali K, Galindo A. Benefits of early surgical repair in fixed subaortic stenosis. *J Am Coll Cardiol* 1997;30:1835–42.
- [11] Coleman DM, Smallhorn JF, McCrindle BW, Williams WG, Freedom RM. Postoperative follow-up of fibromuscular subaortic stenosis. *J Am Coll Cardiol* 1994;24:1558–64.
- [12] Rizolli G, Tiso E, Mazzucco A, Daliento L, Rubino M, Tursi V, Fracasso A. Discrete subaortic stenosis. Operative age and gradient as predictors of late aortic valve incompetence. *J Thorac Cardiovasc Surg* 1993;106: 95–104.
- [13] Gross-Sawicka EM, Nagi HM, Lever HM, Salcedo EE, Fouad-Tarazi FM. Aortoseptal angulation and left ventricular hypertrophy pattern: an echocardiographic study. *J Am Soc Echocardiogr* 1991;4:583–8.
- [14] Lavee J, Porat L, Smolinsky A, Hegesh J, Neufeld HN, Goor DA. Myectomy versus myotomy as an adjunct to membranectomy in the surgical repair of discrete and tunnel subaortic stenosis. *J Thorac Cardiovasc Surg* 1986;92:944–9.
- [15] Rayburn ST, Netherland DE, Heath BJ. Discrete membranous subaortic stenosis: improved results after resection and myectomy. *Ann Thorac Surg* 1997;64:105–9.
- [16] Gale AW, Cartmill TB, Bernstein L. Familial subaortic stenosis. *N Z Med J* 1974;4:576–81.
- [17] Abdallah H, Toomey K, O'Riordan AC, Davidson A, Marks LA. Familial occurrence of discrete subaortic membrane. *Pediatr Cardiol* 1994;15: 198–200.
- [18] de Vries AG, Hess J, Witsenburg M, Frohn-Mulder IM, Bogers AJ, Bos E. Management of fixed subaortic stenosis in childhood. Study of 57 cases. *J Am Coll Cardiol* 1992;19:1013–7.
- [19] Leichter DA, Sullivan I, Gersony WM. Acquired discrete subvalvular aortic stenosis: natural history and hemodynamics. *J Am Coll Cardiol* 1989;15(14):1539–44.
- [20] Oliver JM, Gonzalez A, Gallego P, Sanchez-Recalde A, Benito F, Mesa JM. Discrete subaortic stenosis in adults: increased prevalence and slow rate of progression of the obstruction and aortic regurgitation. *JACC* 2001; 38:835–42.